

# A Case of Osmotic Demyelination Presenting with Severe Hyponatremia

Min Jee Han, M.D.<sup>1</sup>,  
Do Hyoung Kim, M.D.<sup>2</sup>,  
Young Hwa Kim, M.D.<sup>2</sup>,  
In Mo Yang, M.D.<sup>2</sup>,  
Joon Hyung Park, M.D.<sup>2</sup>  
and Moon Ki Hong, M.D.<sup>3</sup>

<sup>1</sup>Department of Internal Medicine, Chung-Ang University Hospital, Chung-Ang University College of Medicine, Seoul,

<sup>2</sup>Department of Internal Medicine, Incheon Christian Hospital, Incheon,

<sup>3</sup>Department of Internal Medicine, National Rehabilitation Center, Seoul, Korea

Received: April 29, 2015

Accepted: June 30, 2015

Corresponding Author: Moon Ki Hong, M.D.  
Department of Internal Medicine, National Rehabilitation Center, 58, Samgaksan-ro, Gangbuk-gu, Seoul 142-884, Korea  
Tel: +82-2-901-1713, Fax: +82-2-901-1899  
E-mail: mk2066@hanmail.net

Osmotic demyelination syndrome is a demyelinating disorder associated with rapid correction of hyponatremia. But, it rarely occurs in acute hyponatremia, and it leads to permanent neurologic symptoms and is associated with high mortality. A 44-year-old woman treated with alternative medicine was admitted with a history of drowsy mental status. Severe hyponatremia (197 mEq/L) with hyperosmolality (415 mOsm/kgH<sub>2</sub>O) was evident initially and magnetic resonance imaging revealed a high signal intensity lesion in the pons, consistent with central pontine myelinolysis. She was treated with 0.45% saline and 5% dextrose water and intravenous corticosteroids. Serum sodium normalized and her clinical course gradually improved. Brain lesion of myelinolysis also improved in a follow-up imaging study. This is the first report of a successful treatment of hyponatremia caused by iatrogenic salt intake, and it confirms the importance of adequate fluid supplementation in severe hyponatremia.

**Key Words:** Hyponatremia, Osmotic demyelination syndrome, Magnetic resonance imaging

This is an Open Access article distributed under the terms of the Creative Commons Attribution Non-Commercial License (<http://creativecommons.org/licenses/by-nc/3.0/>) which permits unrestricted non-commercial use, distribution, and reproduction in any medium, provided the original work is properly cited.

## Introduction

Severe hyponatremia, defined as a rise in the serum sodium concentration to a value exceeding 160 mEq/L, leads to the failure of the brain defense mechanism to adapt itself to change, and therefore, it is associated with high mortality due to encephalopathy<sup>1,2,3</sup>. Osmotic demyelination syndrome (ODS), which includes both central pontine myelinolysis (CPM) and extrapontine myelinolysis (EPM), is one of the encephalopathies that result from extreme fluctuations in serum sodium concentration and plasma osmolality<sup>4</sup>. Only a few case reports have

documented ODS, and it usually occurs during rapid correction of hyponatremia<sup>2</sup>. ODS due to hyponatremia have been reported in 30 adult patients who developed acute hyponatremia due to various etiologies; the anatomical structure most frequently affected by osmotic myelinolysis is central pons<sup>5,6</sup>. Here we present a case of osmotic myelinolysis, which was successfully treated by adequate fluid supplementation.

## Case Report

A 44-year-old woman was admitted to our hospital with a drowsy mental status since a few days ago. She had a



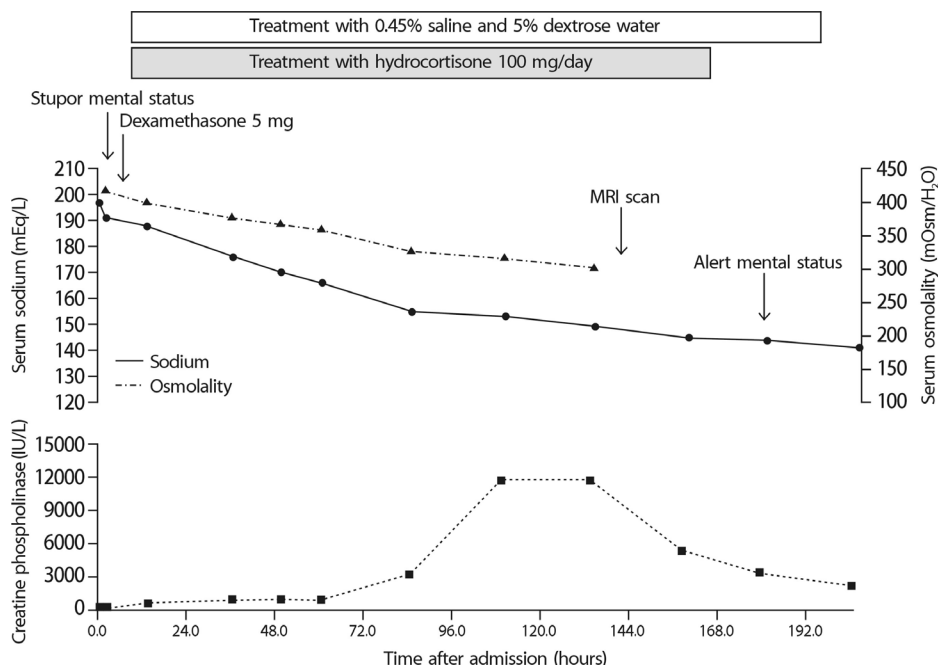

**Fig. 1.** Clinical course of the patient. The upper graph shows the changes in serum sodium and osmolality. The lower part shows the serum creatine phosphokinase level. Brain magnetic resonance imaging was performed on day 6.

history of ulcerative colitis that was treated with medication (oral prednisolone 35 mg/day, mesalazine 3,000 mg/day). Two weeks prior to admission, she had discontinued the steroid treatment and wanted to be treated with alternative medicine that included sodium chloride, multivitamin, and selenium with discontinuation of her regular diet.

Clinically, she was severely dehydrated due to frequent watery diarrhea. She was hypotensive and her blood pressure was 80/50 mmHg. On initial examination, she was stuporous and slightly confused, and she responded only to painful stimuli and had weakness in both arms and legs. A hypoactive deep tendon reflex was present, but there were no other focal neurological deficits or neck stiffness.

Initial blood laboratory test results showed a sodium level of 197 mEq/L (range, 135-146 mEq/L), potassium level of 2.9 mEq/L (range, 3.5-5.3 mEq/L), chloride level of 159 mEq/L (range, 99-108 mEq/L), blood urea nitrogen level of 96 mg/dL (range, 8-19 mg/dL), creatinine level of 1.56 mg/dL (range, 0.67-1.17 mg/dL), serum osmolality of 415 mOsm/kgH<sub>2</sub>O (range, 280-300 mOsm/kgH<sub>2</sub>O), ACTH

level of 3.99 pg/mL (range, 7.2-63.3 pg/mL), and serum cortisol level of 30.84 ug/dL (range, 4.3-22.4 ug/dL). Urinalysis showed a specific gravity of 1.030, osmolality of 885 mOsm/kgH<sub>2</sub>O, urine sodium level of 12.0 mEq/L, and urine creatinine level of 128.1 mg/dL.

The patient was admitted to the medical intensive care unit where intravenous fluids were rapidly administered and serial monitoring of electrolytes and osmolality was started. There was no evidence of adrenal insufficiency, but we intravenously administered dexamethasone 5 mg and hydrocortisone 100 mg/day considering her history of steroid use for protection from adrenal insufficiency. Immediate treatment with 0.45% saline and 5% dextrose water was started along with modification of the rate and concentration so that the fall in serum sodium level did not exceed 0.5 mEq/L/hour. Despite our effort to avoid very rapid correction of hypernatremia, the correction rate exceeded 1 mEq/L/hour (Fig. 1, Table 1).

Six days after admission, the serum sodium level was 149 mEq/L and she had partially recovered her mental status, especially her early depression of consciousness level; however, weakness in all extremities persisted. Diffu-



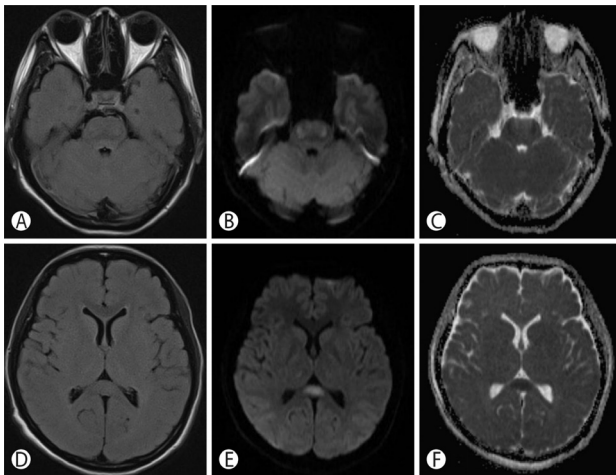

**Fig. 2.** Initial MRI shows multifocal diffusion restriction in bilateral pons and bilateral thalami on DWI (B and E) and low signal intensity lesion in the same portion on ADC maps (C and F). There were very subtle high signal intensity lesions in bilateral central pons on the FLAIR images (A and D). ADC: apparent diffusion coefficient, DWI: diffusion-weighted image, FLAIR: fluid-attenuated inversion recovery, MRI: magnetic resonance image.

sion-weighted (DW) magnetic resonance imaging (MRI) performed on hospital day 6 revealed multifocal, symmetric, diffusion restriction within the lateral pons, thalami, and splenium of the corpus callosum (Fig. 2). However, there were no abnormal signal intensity changes on fluid-attenuated inversion recovery (FLAIR) images. Considering the clinical and radiologic findings, despite the unusual pattern in the pons, our diagnosis was osmotic demyelination syndrome involving both the lateral pontine and extrapontine sites associated with rapid correction of hypernatremia. The patient was closely observed and was treated with corticosteroid therapy and conservative management including nutritional support.

Follow-up MRI performed on hospital day 30 revealed high signal intensity changes in the lateral pons and bilateral thalami on FLAIR images, which were pseudonormalized on DW images (Fig. 3). The previously noted cor-



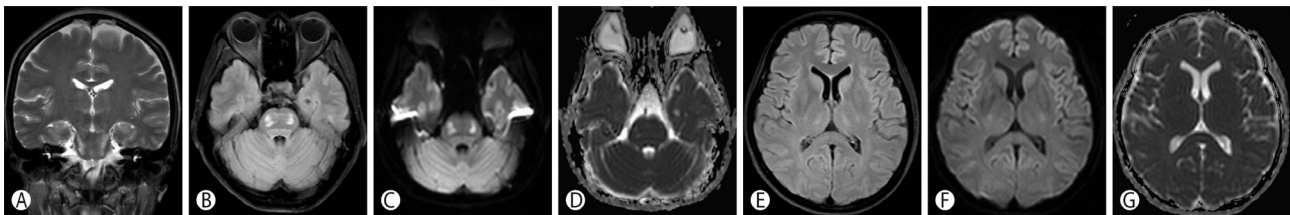

**Fig. 3.** Follow-up MRI performed on hospital day 30 shows symmetric high signal intensity changes in the lateral pons and bilateral thalami on coronal T2-weighted image (A). Previously noted diffusion restriction in bilateral pons and bilateral thalami had resolved on ADC maps (D and G) and diffusion restriction in bilateral central mid-pons, upper pons, and bilateral thalami had disappeared on DWI (B, C, and F).

**Table 1.** Biochemical studies of the patient during hospital stay

	Glucose (mg/dL)	BUN (mg/dL)	Creatinine (mg/dL)	Sodium (mEq/L)	Potassium (mEq/L)	Chloride (mEq/L)	Serum osmolality (mOsm/kgH <sub>2</sub> O)	Urine osmolality (mOsm/KgH <sub>2</sub> O)
Reference	70-110	8-19	0.67-1.17	135-146	3.5-5.3	99-108	280-300	500-1,200
Day 1	103	96	1.56	197	2.9	159	415	885
Day 2	99	81	1.28	188	3.3	156	375	1,110
Day 3	152	47	0.77	176	3.8	143		
Day 4	147	37	0.44	166	3.5	135	357	1,121
Day 5	165	25	0.36	155	3.2	122	326	1,066
Day 6	158	21	0.25	153	3.6	120	316	885
Day 7	124	17	0.23	149	2.8	115	301	859
Day 8	127	9	0.19	145	3.1	109		
Day 9	138	8	0.20	144	2.7	108		
Day 10	123	10	0.18	141	2.8	101		

pus callosum lesion had resolved on FLAIR and DW images. The patient's mental status and motor weakness were improved, and she was discharged to a rehabilitation hospital at hospital day 49. She remained free of neurologic symptoms during the 6-month follow-up period, and the serum sodium concentration had stabilized.

## Discussion

Hypernatremia develops due to a disturbance of water homeostasis involving excessive water loss or excessive solute gain. An exogenous sodium overload can occur accidentally in patients admitted to the intensive care unit due to iatrogenic hypertonic saline infusion, but it occurred in only one patient following deliberate sodium chloride ingestion as per the reports<sup>7</sup>.

ODS usually occurs during a rapid correction of hyponatremia, but it rarely occurs in severe hypernatremia<sup>2</sup>. The mechanism of ODS in hypernatremia is poorly described and understood. Rapid correction of hypernatremia and rapid change from normal serum sodium levels to marked hypernatremia may cause myelinolysis in humans, based on supporting data from animal studies<sup>8</sup>.

ODS includes CPM and EPM, which is evident on computed tomography. However, MRI is the imaging technique of choice because of its greater sensitivity and superior capacity for demonstration of the lesions<sup>10</sup>. The typical radiologic feature of CPM is a trident-shaped, symmetric hyperintense lesion in the central pons with sparing of the periphery on T2-weighted MRI and hypointensity on the T1-weighted image<sup>11</sup>. In cases of EPM, a similar feature is observed frequently in the corpus callosum, basal ganglia, hippocampus, lateral geniculate body, thalamus, cerebellum, and cerebral subcortex, and it is observed infrequently in the midbrain, internal capsule, and medulla oblongata<sup>7,10</sup>. Experimental data suggest that the location of brain lesions depends on the susceptibility to osmotic stress and oligodendrocytes are most susceptible to osmotic stress<sup>10</sup>. Use of conventional MRI sequences with T1- or T2-weighted images often delays the diagnosis<sup>12</sup>. Currently, it appears that DW imaging

with ADC mapping yields higher specificity for ODS lesions with early signal changes after the onset of neurologic symptoms and it may be helpful for early diagnosis of ODS<sup>13,14</sup>. In an analysis of the reported literature data of ODS from 24 hypernatremic patients, the predilection site was more common in EPM (n=10) than in combined CPM/EPM (n=9) or isolated CPM (n=5)<sup>7</sup>. In our case, lesions were located in both pontine and extrapontine sites. However, the pontine lesion showed an unusual pattern involving the lateral part of the pons with sparing of both central and peripheral fibers. In our opinion, like differences in the predilection site of CPM and EPM, regional differences in susceptibility to osmotic stress within the pons might be responsible for the unusual pattern.

Reported clinical features of CPM included tetraparesis, pseudobulbar palsy, early depression of consciousness level, seizure, cerebellar ataxia, and other brainstem features. Our patient had tetraparesis and prominent flaccidity, which have especially been described soon after the onset of ODS.

The principles of the treatment of hypernatremia are the correction of the underlying causes and the prevailing hypertonicity. Especially, the rate of correction of hypernatremia is important because it is related to fetal brain edema. The standard recommendation for the correction rate is that because hypernatremia develops over a period of hours, rapid correction that reduces the serum sodium concentration by 1 mEq/L/hour improves the prognosis. For longer or unknown duration, reduction in the serum sodium concentration at a maximal rate of 0.5 mEq/L/hour or a fall in the serum sodium concentration of 10 mEq/L/day is recommended to prevent cerebral edema<sup>9</sup>. In our case, the correction rate of hypernatremia was significantly greater than the recommended correction rate (15 mEq/L over the first 24 hours). Fortunately, the patient did not develop brain edema and convulsions.

Recently, there have been reports suggesting that corticosteroids may improve the outcome of hypernatremic demyelination. Dexamethasone had a protective role against osmotic induced demyelination in rats<sup>10</sup> and five patients who received corticosteroids had better outcomes<sup>11</sup>.

Corticosteroids protect the brain blood barrier and play a critical role in protecting against demyelination<sup>12)</sup>. However, we used dexamethasone 5 mg and hydrocortisone 100 mg/day considering her history of steroid use for protection from adrenal insufficiency. We used steroids solely to prevent adrenal insufficiency; hence, we do not know exactly what are the effects of corticosteroid therapy for prevention of ODS.

In summary, this is the first report of a successful treatment of hyponatremia caused by iatrogenic salt intake with corticosteroids, and it confirms the importance of adequate fluid and corticosteroid supplementation in severe hyponatremia.

### Conflicts of Interest

The authors have no financial interests to disclose.

### References

1. Samuels MA, Seifter JL: Encephalopathies caused by electrolyte disorders. *Semin Neurol* 31:135-138, 2011
2. Naik KR, Saroja AO: Seasonal postpartum hyponatremic encephalopathy with osmotic extrapontine myelinolysis and rhabdomyolysis. *J Neurol Sci* 291:5-11, 2010
3. Arieff AI: Central nervous system manifestations of disordered sodium metabolism. *Clin Endocrinol Metab* 13: 269-294, 1984
4. Adroge HJ, Madias NE: Hyponatremia. *N Engl J Med* 342:1581-1589, 2000
5. An JY, Park SK, Han SR, Song IU: Central pontine and extrapontine myelinolysis that developed during alcohol withdrawal, without hyponatremia, in a chronic alcoholic. *Intern Med* 49:615-618, 2010
6. Ismail FY, Szollics A, Szollics M, Nagelkerke N, Ljubisa-vljevic M: Clinical semiology and neuroradiologic correlates of acute hyponatremic osmotic challenge in adults: A literature review. *Am J Neuroradiol* 34:2225-2232, 2013
7. Machino T, Yoshizawa T: Brain shrinkage due to acute hyponatremia. *Neurology* 67:880, 2006
8. Ayus JC, Armstrong DL, Arieff AI: Effects of hyponatremia in the central nervous system and its therapy in rats and rabbits. *J Physiol* 492:243-255, 1996
9. Adroge HJ, Madias NE: Hyponatremia. *N Engl J Med* 342:1493-1499, 2000
10. Sugimura Y, Murase T, Takefuji S, Hayasaka S, Takagishi Y, Oiso Y, et al.: Protective effect of dexamethasone on osmotic-induced demyelination in rats. *Exp Neurol* 192: 178-183, 2005
11. Sakamoto E, Hagiwara D, Morishita Y, Tsukiyama K, Kondo K, Yamamoto M: Complete recovery of central pontine myelinolysis by high dose pulse therapy with methylprednisolone. *Nihon Naika Gakkai Zasshi* 96: 2291-2293, 2007
12. Adler S, Verbalis JG, Meyers S, Simplaceanu E, Williams DS: Changes in cerebral blood flow and distribution associated with acute increases in plasma sodium and osmolality of chronic hyponatremic rats. *Exp Neurol* 163:63-71, 2000
13. Cramer SC, Stegbauer KC, Schneider A, Mukai J, Maravilla KR: Decreased diffusion in central pontine myelinolysis. *Am J Neuroradiol* 22:1476-1479, 2001
14. Ruzek KA, Campeau NG, Miller GM: Early diagnosis of central pontine myelinolysis with diffusion-weighted imaging. *Am J Neuroradiol* 25:210-213, 2004