Obstetrics & Gynecology Science

Vol. 66, No. 3, 2023



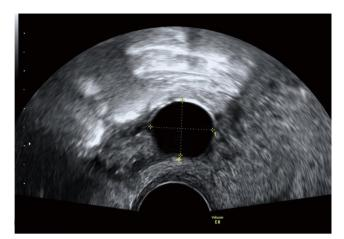

Supplement Fig. 2. Characteristics of paratubal cysts on US. A simple anechoic locular cyst distant from the nearby ovary without septations, solid portions, or vegetations. US, ultrasonography.