## **Obstetrics & Gynecology Science**

Obstet Gynecol Sci 2020 Jul 30. [Epub ahead of print]

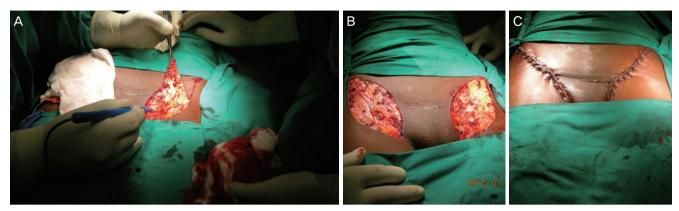

**Supplementary Fig. 5.** Intraoperative photograph showing harvesting full-thickness skin grafts. (A, B) Bilateral harvesting of full-thickness skin grafts, (C) wound was closed and sutured (after harvesting the full-thickness skin graft) using a synthetic absorbable suture.