Obstetrics & Gynecology Science

K.G.Paul, et al. Congenital uterovaginal abnormalities



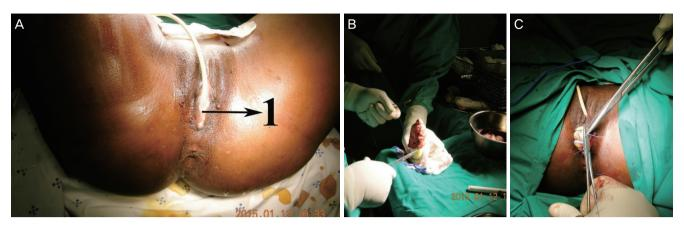

Supplementary Fig. 4. Intraoperative photographs showing McIndoe vaginoplasty. (A) Urinary catheterization under anaesthesia; 1, congenital absence of the vagina. (B) Mould lined by the full-thickness skin graft. (C) Mould lined by the full-thickness skin graft inserted into the newly constructed vaginal space.