Obstetrics & Gynecology Science

Obstet Gynecol Sci 2020 Jul 30. [Epub ahead of print]



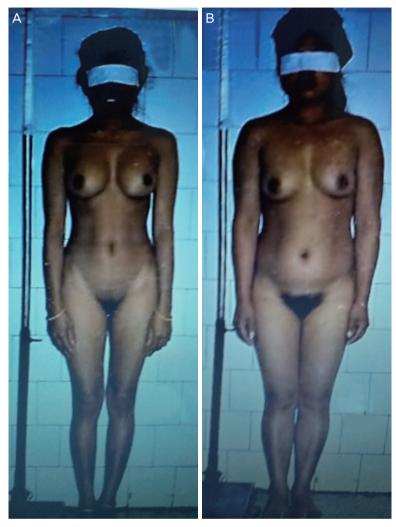

Supplementary Fig. 3. Photographs of patients (A, B) with complete androgen insensitivity syndrome with well-developed secondary sexual characteristics. The patient has a 46, XY karyotype and bilateral testicular tissue in the inguinal canal with an absence of ovaries, uterus, uterine tubes, vagina, and an imperforate hymen.