dmj

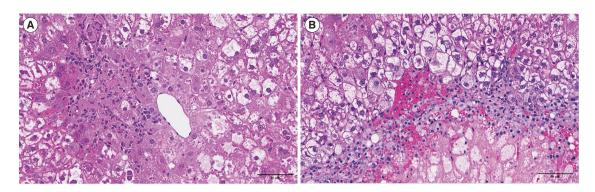

Supplementary Fig. 4. Representative images of liver sections stained with H&E from db/db mice with diminazene aceturate (DIZE). Massive hepatic necrosis with variable degrees of immune cell infiltration (A, H&E stain, 200×) and moderate to severe ballooning of hepatocytes with lobular inflammation were shown (B, H&E stain, 200×).