## Clinical and Experimental Otorhinolaryngology

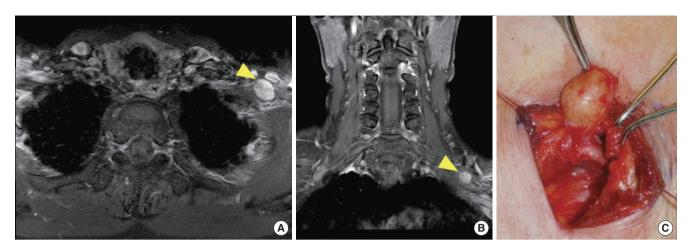

Supplementary Fig. 2. Case 2 was a 59-year-old man with a brachial plexus schwannoma originating from the C5/6 trunk. (A) Preoperative MRI (axial). (B) Preoperative MRI (coronal). (C) Intraoperative findings. Arrowhead (A), brachial plexus schwannoma in axial section; arrowhead (B), brachial plexus schwannoma in coronal section. MRI, magnetic resonance imaging.