

1

<sup>1</sup>, <sup>2</sup>, <sup>3</sup>

최유리<sup>1</sup> · 이찬희<sup>1</sup> · 강이화<sup>1</sup> · 차민섭<sup>1</sup> · 김하나<sup>1</sup> · 기정혜<sup>2</sup> · 박수미<sup>3</sup>

= Abstract =

**A Case of Systemic Lupus Erythematosus Presenting with Acute Pancreatitis**

Yu-ri Choi<sup>1</sup>, Chan Hee Lee<sup>1</sup>, Ea Wha Kang<sup>1</sup>, Min Seob Cha<sup>1</sup>,  
Ha-na Kim<sup>1</sup>, Jeong Hye Kie<sup>2</sup>, Su-mi Park<sup>3</sup>

*Departments of Internal Medicine<sup>1</sup>, Pathology<sup>2</sup>, Radiology<sup>3</sup>,  
National Health Insurance Corporation Ilsan Hospital, Goyang, Korea*

Systemic lupus erythematosus (SLE) is a multisystem inflammatory disorder mediated by autoantibodies and immune complexes that exhibit a range of symptoms. Although thirty-five to forty percent of patients with SLE show signs or symptoms of gastrointestinal involvement, acute pancreatitis is an uncommon complication of SLE, and SLE presenting with acute pancreatitis is extremely rare. We report a case of a 28-year-old female SLE patient who initially presented with acute abdominal pain and elevated pancreatic enzyme levels. The patient was diagnosed clinically with acute pancreatitis and then with SLE after further investigations. Her condition improved after high dose steroid therapy.

**Key Words:** Systemic lupus erythematosus, Acute pancreatitis

서론

35~40% , , (1,2).

<접수일 : 2009년 10월 19일, 수정일 (1차 : 2010년 1월 12일, 2차 : 2010년 2월 22일, 3차 : 2010년 3월 5일)  
심사통과일 : 2010년 3월 5일>

※통신저자 : 이 찬 희

경기도 고양시 일산구 백석동

국민건강보험공단 일산병원 내과

Tel : 031) 900-0575, Fax : 031) 900-0343, E-mail : chanheell@paran.com

(3). 1,000 0.4~1.1  
Wang (4)  
70  
1 (5).

# 증 례

환 자: 28  
주 소:  
현병력: 2

과거력:  
가족력:  
진찰소견: 90/60 mmHg, 133  
/ , 20 / , 39.5°C

검사실 소견: 2,900/mm<sup>3</sup>  
(seg 72.6%), 12.1 g/dL, 36.3%,  
97,000/mm<sup>3</sup>  
52 mg/dL, 3.7 mg/dL,  
1.2 mg/dL, 7.2 g/dL, 2.4 g/dL,  
(AST) 116 IU/L,  
(ALT) 22 IU/L, 341 IU/L  
( : 36~128 IU/L), 406 IU/L ( : 22~51 IU/L)  
132 mEq/L, 3.2 mEq/L, 104 mEq/L  
3(+) 3(+)  
0~2 . 24

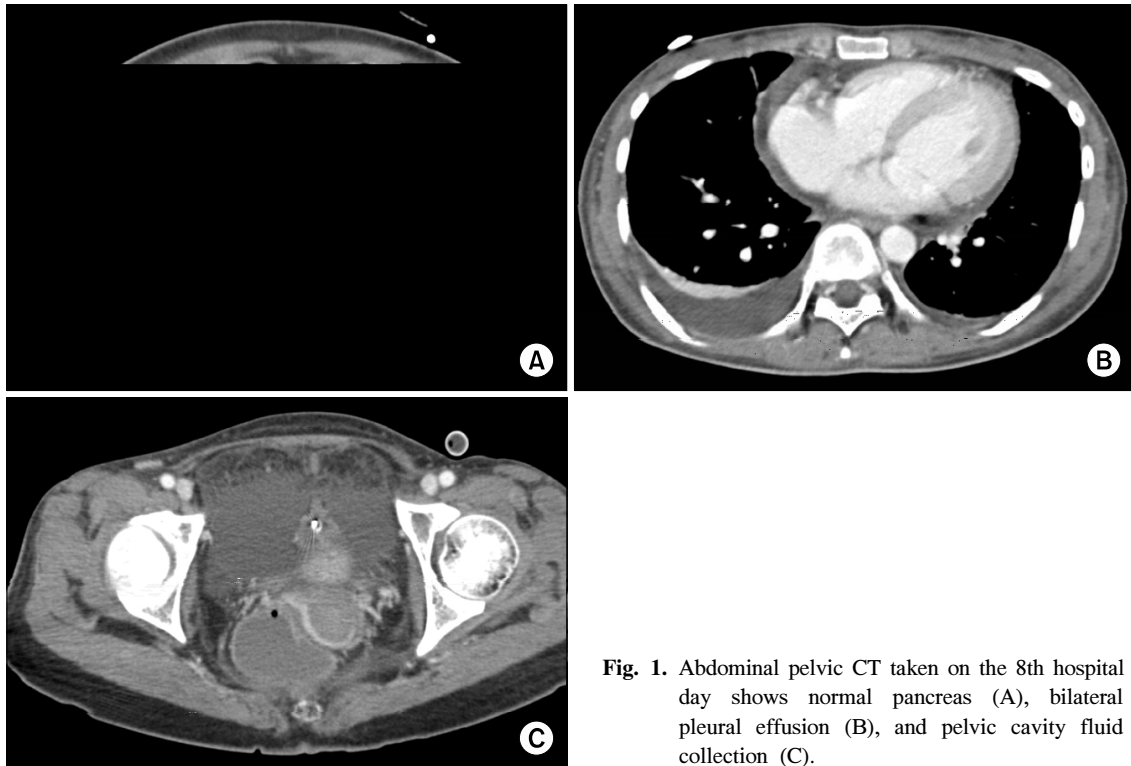

Fig. 1. Abdominal pelvic CT taken on the 8th hospital day shows normal pancreas (A), bilateral pleural effusion (B), and pelvic cavity fluid collection (C).

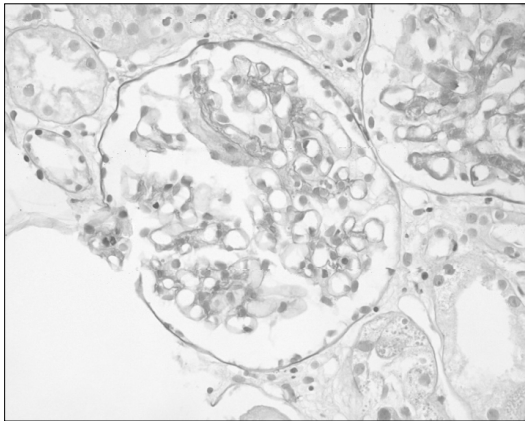

**Fig. 2.** Two cores of the renal cortex and medulla with up to 30 glomeruli were obtained. The figure reveals two glomeruli showing segmentally increased mesangio-endocapillary cellular proliferation.

ved c

2~27%  
76% (3,7),  
55% (3).

(8), Breuer 83%  
(3) azathioprine, cyclophosphamide  
(1.7 g/dL→  
2.8 g/dL)

## 요 약

(78%), (65%),  
(44%), (81%),  
(59%), (48%)

## 참고문헌

- 1) Wallace DJ, Hahn BH. Dubois' Lupus Erythematosus. 7th ed. p. 829-47, Philadelphia, Lippincott Williams & Wilkins, 2006.
  - 2) Hoffman BL, Katz WA. The gastrointestinal manifestations of systemic lupus erythematosus: a review of the literature. Semin Arthritis Rheum 1980;9:237-47.
  - 3) Breuer GS, Baer A, Dahan D, Neshet G. Lupus-associated pancreatitis. Autoimmunity Reviews 2006; 5:314-8.
  - 4) Wang F, Wang NS, Zhao BH, Tang LQ. Acute pancreatitis as an initial symptom of systemic lupus erythematosus: a case report and review of the literature. World J Gastroenterol 2005;11:4766-8.
  - 5) Chung JS, Kong JM, Yun SH. A Case of acute pancreatitis is as a complication of systemic lupus erythematosus. Korean J Nephrol 1999;18:652-5.
  - 6) Park YB, Suh CH, Ko WK, Lee WK, Lee CW, Lee CH, et al. A case of acute pancreatitis in systemic lupus erythematosus. Korean J Rheumatol 1998;5:87-
- 98%  
dsDNA (73%) (75%) (3).  
(3,6,8).  
azathio-  
prine (3,5-7).

- 102.
- 7) Park DJ, Kim HW, Rhim HY, Choi MY, Park SH, Lee SH, et al. Two cases of systemic lupus erythematosus that developed acute pancreatitis. Korean J Internal Medicine 1995;48:253-61.
- 8) Shin GT, Ma KA, Han DS, Jung HJ, Yim HY, Kim DH, et al. A case of acute pancreatitis as a complication of systemic lupus erythematosus. Korean J Nephrol 1997;16:809-13.
- 9) Hyun JH, Ryu HS, Song KK, Kim KH, Lee HS, Kim SJ, et al. Two case of acute pancreatitis in systemic lupus erythematosus. Korean J Gastroenterol 1998;32: 407-11.
- 10) Hochberg MC. Updating the American College of Rheumatology revised criteria for the classification of systemic lupus erythematosus. Arthritis Rheum 1997; 40:1725.