



: 1 1

. . .

2 , 1

가 . 35

1 , , CT

(Endometriosis)

가 15%

11.9%

(amniocentesis)

(1).

(episiotomy scar endometrioma)

(2).

1

CT

35 가 가

3 가

6 가

가

(Fig. 1)

2.4 × 3.5 cm

(calcification)

가

. CT (Fig. 2)

(Fig. 3)

Fig. 1. Ultrasound shows irregularly margined hypoechoic mass in the right perianal region.

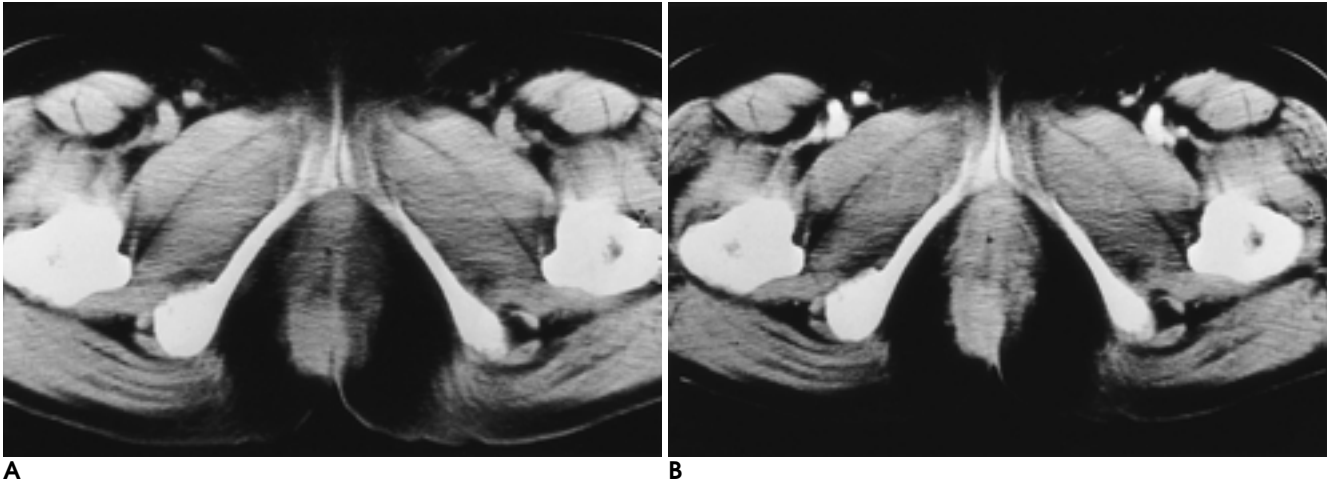

Fig. 2. **A.** Noncontrast CT scan shows a mass in subcutaneous fat layer, isodense to the muscle.
B. Contrast enhanced CT scan shows homogeneous enhancement of the mass.



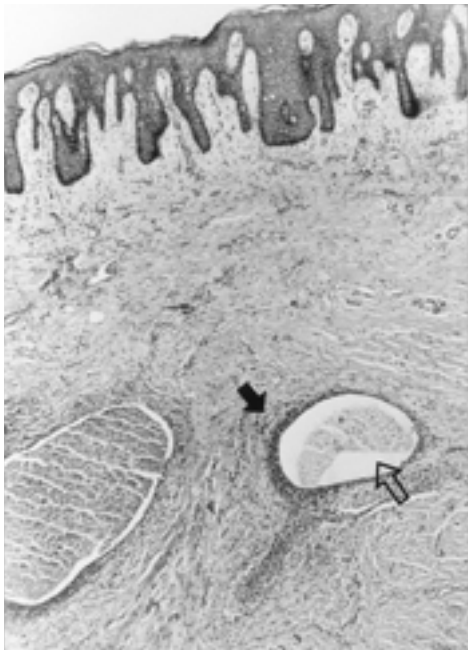

Fig. 3. Pathologic finding of specimen.
 Microscopic finding shows glandular and stromal elements (arrow) of endometrial tissue with hemorrhage (open arrow).
 (H and E stain, $\times 40$)

가 가
 (3). 가
 가 가
 (transportation theory)
 가
 가
 (4),
 (5). (metaplasia theory)
 (primitive multipotent mesenchymal cell)
 가
 가
 (6).
 (7).

CT
 가 15% 40%
 (rectovaginal septum)
 8, 9).
 (2,

1. Scott RB, TeLinde RW. External endometriosis: The scourge of the private patient. *Ann Surg* 1950;131:697-720
2. Yackovich FH, Bender GN, Tsuchida AM. Case Report: Peri-anal Episiotomy Scar Endometrioma Imaged by CT and Sector Endoluminal Ultrasound. *Clin Radiol* 1994;49:578-579
3. Steck WD, Helwing EB. Cutaneous endometriosis. *Clin Obstet Gynecol* 1966;9:373-383
4. Ferrari BT, Shollenbarger DR. Abdominal wall endometriosis following hypertonic saline abortion. *JAMA* 1977;238:56-57
5. Kaunitz A, Di Sant 'agnese PA. Needle tract endometriosis : an unusual complication of amniocentesis. *Obstet Gynecol* 1979;54:753-755
6. Vincent LM, Mittelstaedt CA. Sonographic demonstration of endometrioma arising in caesarean scar. *J Ultrasound Med* 1985;4:437-438
7. Alcazar JL, Laparte C, Jurado M, Lopez-Garcia G. The role of transvaginal ultrasonography combined with color velocity imaging and pulsed Doppler in the diagnosis of endometrioma. *Fertil Steril* 1997;67:487-491
8. Buy JN, Ghossain MA, Mark AS, et al. Focal hyperdense areas in endometriomas: A characteristic finding on CT. *AJR Am J Roentgenol* 1992;159:769-771
9. CT
1999;40:289-292

J Korean Radiol Soc 2000;43:339 - 341

Perianal Episiotomy Scar Endometrioma: A Case Report¹

Wei Chiang Liu, M.D., Kyo Nam Kim, M.D., Soo Ah Kim, M.D., Soon Yong Kim, M.D.

¹Department of Radiology, Sung Ae General Hospital

Endometrioma is a common clinical condition, but cases in which an episiotomy scar is present are, however, rare: only two cases have been reported in obstetric journals, and one other in a radiologic journal. All three were in English. We encountered a case in which a solitary endometrioma was present in the perineal region beneath an episiotomy scar. An irregularly marginated hypoechoic mass was revealed by US, and a discrete homogeneous enhancing mass by CT.

Index words : Perineum, neoplasms
Endometriosis
Computed tomography (CT), ultrasound (US)

Address reprint requests to : Wei Chiang Liu, M.D., Department of Radiology, Sung Ae General Hospital
451-5, Shingil-dong, Yongdeungpo-gu, Seoul 150-051, Korea.
Tel. 82-2-8407-181 Fax. 82-2-8407-187 E-mail : liuwei@hananet.net

ERASMUS COURSE ON MAGNETIC RESONANCE IMAGING (EMRI) : CENTRAL NERVOUS SYSTEM II IN ANTWERP (2000 9 1-6)

venue: University Hospital Antwerp, Edegem, Belgium.
contact: Prof. Dr. P.M. Parizel, Dept. of Radiology,
Wilrijkstraat 10, B-2650 Edegem, Belgium.
(tel: 32-3-8213732; fax: 32-3-8252026;
E-mail: parizelp@uia.ua.ac.be)

ANNUAL CONGRESS EUROPEAN ASSOCIATION OF NUCLEAR MEDICINE (2000 9 2-6)

venue: Palais des Congrès(P. Maillot), Paris, France.
contact: EANM Paris 2000, Fac. de Méd. St-Antoine,
27, rue de Chaligny, F-75012 Paris, France.
(tel: 33-1-44688845; fax: 33-1-44688846;
E-mail: congress@eanm-paris2000.com)

21ST INTERNATIONAL CONGRESS OF RADIOLOGY (ICR 2000)/20TH INTERAMERICAN CONGRESS OF RADIOLOGY /46TH ARGENTINE CONGRESS OF RADIOLOGY (2000 9 4-8)

venue: Sheraton Buenos Aires Hotel, Buenos Aires, Argentina.
contact: Soc. Argentina de Radiologia, Mrs. G.V. Lallana de Nápoli, Tucumán 2075, 1050 Buenos Aires, Argentina.
(tel: 54-1-374-6487; fax: 54-1-374-6487/4651;
E-mail: info@icr2000.org.ar)

PRACTICAL TRAINING IN INTERVENTIONAL RADIOLOGY COURSE (2000 9 4-8)

venue: Malmö University Hospital, Malmö, Sweden.
contact: Dr. Anders Lunderquist, M.D.
Svenska Vägen 48, 5-226 39 Lund, Sweden.
(tel: 46-46-2115656; fax: 46-46-2115656; E-mail:
lunderquist hands on course@ebox. tnet.net.)

CIRSE 2000-ANNUAL MEETING AND POSTGRADUATE COURSE OF THE CARDIOVASCULAR AND INTERVENTIONAL RADIOLOGICAL SOCIETY OF EUROPE (2000 9 10-14)

venue: MECC, Maastricht, The Netherlands.
contact: CIRSE 2000, Bellerivestrasse 42, CH-8008 Zürich, Switzerland.
(tel: 41-1-3849330; fax: 41-1-3849339;
E-mail: office@cirse.org)

ULTRASOUND 2000: 1ST INTERNATIONAL ULTRASOUND SYMPOSIUM (2000 9 10-14)

venue: Gazi University, Istanbul, Turkey.
contact: Valör Tourism and Travel Ag., Portakalçiçeği Sokak
2/7, A, Ayrancı, 06690 Ankara, Turkey.
(tel: 90-312-4402490/4409758; fax: 90-312-4474610)

ANNUAL CONFERENCE OF THE INTERNATIONAL IMAGING SCIENCE AND TECHNOLOGY SOCIETY (2000 9 11-14)

venue: Montreal, QC, USA.
contact: Pam Forness, 7003 Kilworth LA, Springfield, VA
22151, USA
(tel: 1-703-6429090; fax: 1-703-6429094)

17TH ANNUAL MEETING EUROPEAN SOCIETY FOR MAGNETIC RESONANCE IN MEDICINE AND BIOLOGY (2000 9 14-17)

venue: Palais des Congrès, Paris, France.
contact: ESMRMB Secretariat, Neutorgasse 9/2a, A-1010 Vienna, Austria.
(tel: 43-1-5351306; fax: 43-1-5357041;
E-mail: office@esmrmmb.org)

NICER HORIZON COURSE ADVANCED CHEST IMAGING (2000 9 15-17)

venue: Churchill College, Cambridge, United Kingdom.
contact: Britt D. Olsen, Course Secretary NICER,
The NICER Inst., P.O. Box 4220 Torshov, N-0401 Oslo, Norway.
(tel: 47-23185118/5867; fax: 47-23186015)

THE UNIVERSITY OF UTAH DEPARTMENT OF RADIOLOGY FIFTH ANNUAL INTENSIVE INTERACTIVE HEAD AND NECK IMAGING COURSE (2000 9 15-17)

venue: University of Utah, Salt Lake City, Utah, USA.
contact: CME, The University of Utah, School of Medicine,
Rm 1C117, 50 North Medical Drive, Salt Lake City,
Utah 84132, USA.
(tel: 1-801-5818664; fax: 1-801-5812647)

VANCOUVER IMAGING UPDATE (2000 9 15-22)

venue: Pan Pacific Hotel, Vancouver, B.C., Canada.
contact: Dr. Peter L. Cooperberg, Radiology Dept., St.
Paul's, 1081 Burrard Street, Vancouver, B.C.,
Canada.
(tel: 1-604-6315026; fax: 1-604-6315283;
E-mail: cooperb@unixg.ubc.ca)

SIX-WEEK RADIOLOGIC PATHOLOGY COURSE (2000 9 18-27)

venue: Washington, DC, USA.
contact: Mr. Arnold Gittleson, Armed Forces Inst. of
Pathology, 14th St. and Alaska Ave. N.W.,
Washington D.C. 20306, USA.
(tel: 1-202-7822272; fax: 1-202-7828124)

ANNUAL MEETING AMERICAN OSTEOPATHIC COLLEGE OF RADIOLOGY (2000 9 20-24)

venue: Princess Hotel, Scottsdale, Az, USA.
contact: Rhonda Boehner, 119 E 2nd Street, Milan, MO
63556, USA.
(tel: 1-816-2654011; fax: 1-816-2653494)