

# Advantages of anterior inferior alveolar nerve block with felypressin-propitocaine over conventional epinephrine-lidocaine: an efficacy and safety study

Hazuki Shinzaki, Katsuhisa Sunada

Department of Dental Anesthesiology, The Nippon Dental University, School of Life Dentistry at Tokyo, Tokyo, Japan

**Background:** Conventional anesthetic nerve block injections into the mandibular foramen risk causing nerve damage. This study aimed to compare the efficacy and safety of the anterior technique (AT) of inferior alveolar nerve block using felypressin-propitocaine with a conventional nerve block technique (CT) using epinephrine and lidocaine for anesthesia via the mandibular foramen.

**Methods:** Forty healthy university students with no recent dental work were recruited as subjects and assigned to two groups: right side CT or right side AT. Anesthesia was evaluated in terms of success rate, duration of action, and injection pain. These parameters were assessed at the first incisor, premolar, and molar, 60 min after injection. Chi-square and unpaired t-tests were used for statistical comparisons, with a P value of < 0.05 designating significance.

**Results:** The two nerve block techniques generated comparable success rates for the right mandible, with rates of 65% (CT) and 60% (AT) at both the first molar and premolar, and rates of 60% (CT) and 50% (AT) at the lateral incisor. The duration of anesthesia using the CT was  $233 \pm 37$  min, which was approximately 40 min shorter than using the AT. This difference was statistically significant ( $P < 0.05$ ). Injection pain using the AT was rated as milder compared with the CT. This difference was also statistically significant ( $P < 0.05$ ).

**Conclusions:** The AT is no less successful than the CT for inducing anesthesia, and has the added benefits of a significantly longer duration of action and significantly less pain.

**Key Words:** Anterior technique for mandibular nerve block; Felypressin; Inferior alveolar nerve blocks.

## INTRODUCTION

The mandibular molar region is difficult to anesthetize with infiltration anesthesia. This is because its dense bone tissue makes it hard for an anesthetic to infiltrate the area. Localized inflammation also reduces the effectiveness of infiltration anesthesia by lowering the pH, thus decreasing the available amount of free base-type anesthetics [1,2]. In contrast, conduction anesthesia (nerve block) of the mandibular foramen provides effective anesthesia of this area, by acting directly on the nerves that run through the pterygomandibular space. Furthermore, when using

nerve block techniques, the anesthetic is administered directly to the central nervous system, making this method less susceptible to the effects of local inflammation. Mandibular foramen nerve block is therefore an extremely effective method of molar anesthesia. However, during conventional nerve block (the conventional technique; CT), the tip of the needle is inserted as close as possible to the inferior alveolar nerve, leading to a high risk of nerve damage. As an alternative, Takasugi et al. suggested the use of a proximal nerve block (the anterior technique, AT), in which the tip of the needle is placed as far as possible towards the oral side of the pterygomandibular space [3]. In this way, the needle is

distant from the inferior alveolar nerve, so the risk of causing nerve damage is lessened. In addition, a very fine needle can be used because of the shallow insertion depth, thereby reducing the pain felt by patients [3].

Generally, epinephrine-lidocaine (EL) is used for nerve block when performing the CT, but epinephrine causes elevated blood pressure and tachycardia. Thus, the dose of epinephrine must be as low as possible when administering local anesthesia, especially in patients with circulatory disorders. In contrast, the vasoconstrictor felypressin enhances the effect of local anesthetics without affecting the heart [4]. Indeed, the combination of felypressin and propitocaine (FP) is widely used as a local anesthetic for patients with circulatory disorders. Hypothetically, proximal nerve block using FP and the AT could induce anesthesia with no effect on heart function, and with a low risk of nerve damage. However, this combination has not been tested during mandibular anesthesia for dental procedures.

The present study compared the efficacy and safety of an AT nerve block using FP with a CT nerve block using EL in healthy subjects, by analyzing anesthetic success rate, duration, and injection-mediated pain. The experimental design addressed the first incisor, premolar, and molar of the right mandible independently, for possible asymmetry in anesthetic responses.

## MATERIALS AND METHODS

### 1. Subjects

The subjects comprised 40 ASA Grade 1 students recruited at our dental university school. The exclusion parameters were: age < 18 years, dental procedures in the past 3 months, or any medication that may have affected the response to anesthesia. This study was approved by the Ethics Committee of our university school and was performed in accordance with their guidelines and the guidelines of the Declaration of Helsinki. All subjects provided their written informed consent upon sufficient understanding of the purpose and

objective of the study.

### 2. Methods of anesthesia

The 40 subjects were randomly assigned to two treatment groups of 20 subjects each, according to the type and position of anesthesia: right CT or right AT. The effects of each anesthetic procedure were measured on the mandibular lateral incisor, mandibular first premolar, and mandibular first molar. The exclusion factors for individual teeth were: (1) nonvital, (2) untreated caries, or (3) a MOD inlay or more significant restoration. If any of the three teeth in each patient was excluded, the test was conducted instead on the central incisor, second premolar, or second molar located on the same side.

All the anesthetic operations were carried out by the same dental anesthesiologist, and the subject was not told which method had been used. The anesthesiologist carried out the procedures while standing on the right side of the patient.

#### 2.1. Conventional nerve block technique

The subject was immobilized in the seated position so that the mandibular occlusal plane was parallel with the floor when the mouth was opened maximally. A 27 G, 21 mm dental disposable syringe needle was inserted 1 cm above the mandibular occlusal plane, in the depression between the internal oblique line and the pterygomandibular fold. The needle was inserted to a depth of 20 mm from the opposing first premolar, with the bevel facing the bone. After a negative suction test had been confirmed, 1.8 ml of EL (2% lidocaine containing 1:80,000 epinephrine) was administered over 1 min [5].

#### 2.2. Anterior nerve block technique

The body posture and insertion point were the same as for the CT. However, for the AT, a 33 G, 12 mm dental disposable syringe needle was inserted to a depth of 12 mm from the opposing first molar, with the bevel facing the bone. After a negative suction test had been confirmed, 1.8 ml of FP (3% propitocaine containing 0.03 IU/ml felypressin) was administered over 1 min.

### 3. Measurement of anesthetic effects

#### 3.1. Anesthesia success rate

(i) After the teeth concerned had been protected against moisture with cotton wool rolls and gauze and thoroughly dried, the probe of a Digitest electric tooth vitality tester (Parkell Inc., USA) with the tip smeared with electrocardiography gel was placed in contact with healthy enamel at a point midway between the incisal and gingival margins.

(ii) The stimulus strength was increased from 0 to a maximum of 64 over a 20-s period. The value at which the subject felt pain was taken as the threshold value. Measurements were performed twice for each tooth, and the mean value was calculated as the final measured value for each tooth.

(iii) The pain threshold was measured at 5-min intervals, from 5 min to 60 min after the anesthetic injection.

(iv) The absence of a response to the maximum stimulus was defined as "successful anesthesia."

(v) The anesthesia success rate for each tooth concerned was calculated by dividing the number of subjects for whom successful anesthesia was achieved by the total number of subjects.

(vi) The pre-anesthesia value was considered the base threshold value. If the pain threshold had not increased within 10 min after administration, this was considered unsuccessful anesthesia and measurement was terminated.

#### 3.2. Anesthesia duration

The anesthetic effect was considered to be manifested when the subjects experienced a paralysis sensation in the lower lip. Sensation in the subjects' lower lips was checked at 15-min intervals, and the duration of action

was taken as the time from the induction of anesthesia to the time when the anesthetic effect had worn off. This was not measured in subjects for whom anesthesia was unsuccessful.

#### 3.3. Pain upon administration of anesthesia

The subjects were asked to rate the pain when anesthesia was administered according to a 4-point scale: 0, no pain; 1, mild pain (pain is perceptible but not uncomfortable); 2, moderate pain (uncomfortable but bearable); 3, severe pain (unbearable pain).

### 4. Statistical analysis

Achi-square (2) test was used to compare anesthesia efficiency and discomfort levels, and an unpaired t-test was used to compare the duration of action, with a P value 0.05 regarded as significant.

## RESULTS

There were no significant differences on the right side between those subjects who underwent the CT versus those who underwent the AT in terms of age or sex (Table 1).

#### 1. Anesthesia success rate

The success rate after 60 min was 65% for the CT and 60% for the AT at the first molar, 65% for the CT and 60% for the AT at the first premolar, and 60% for the CT and 50% for the AT at the lateral incisor (Figs. 1-3). There were no significant differences between the success rates of the CT versus the AT at any tooth.

Table 1. Characteristics of experimental subjects

Side	Anesthesia method	Age <sup>*</sup>	Male:Female
Right	CT (n = 20)	25.9 ± 3.2	11:9
	AT (n = 20)	24.9 ± 2.9	13:7

<sup>\*</sup>(Mean ± standard deviation)

## 2. Duration of action

The two nerve block techniques were compared in terms

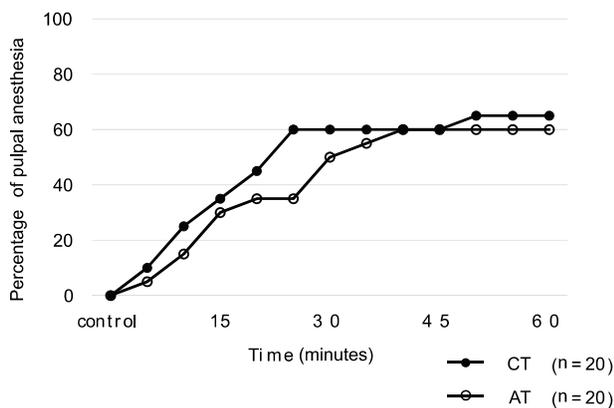

Fig. 1. Anesthetic effectiveness rate on the first molar. No significant differences were found between the conventional technique with epinephrine-lidocaine (EL) and the anterior technique using felypressin-propitocaine (FP).

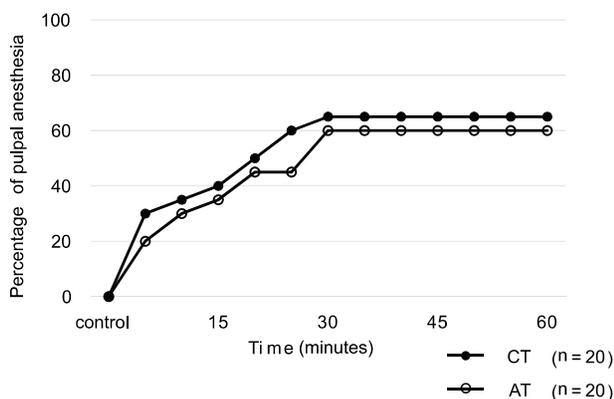

Fig. 2. Anesthetic effectiveness rate on the first premolar. No significant differences were found between the conventional technique with epinephrine-lidocaine (EL) and the anterior technique using felypressin-propitocaine (FP).

of duration of anesthesia based on lip numbness. The duration of action was significantly shorter for the CT (233 ± 37.5 min) than for the AT (267 ± 37.2 min; P < 0.05) (Table 2). These results show that the AT provides a longer duration of anesthesia than the CT.

## 3. Pain from anesthetic administration

For the CT, pain upon administration of anesthesia was most often rated as 1 on the 0–3 scale described above, followed by 2. For the AT, it was most often rated as 1, followed by 0, on the same 0–3 scale. There was no significant difference between the groups (Table 3). No subject in either group complained of difficulty in opening their mouth after the procedure.

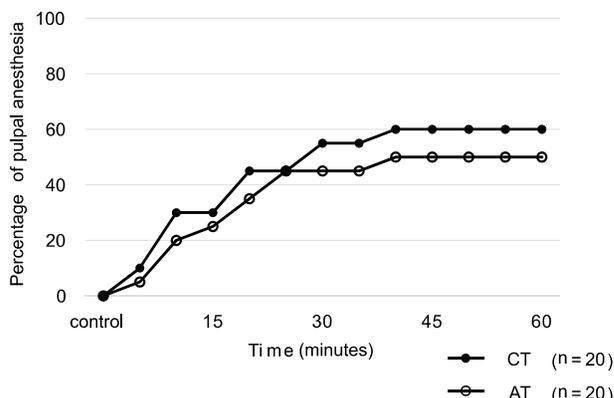

Fig. 3. Anesthetic effectiveness rate on the right incisor. No significant differences were found between the conventional technique with epinephrine-lidocaine (EL) and the anterior technique using felypressin-propitocaine (FP).

Table 2. Duration of anesthesia

Side	Anesthesia method	Duration (min) <sup>†</sup>
Right	CT (n = 15)	233 ± 37.5
	AT (n = 15)	267 ± 37.2 <sup>†</sup>

<sup>†</sup>Presented as mean ± standard deviation

<sup>†</sup>P < 0.05 vs. Conventional anesthesia

Table 3. Percentages and pain ratings

Anesthesia method	0:No pain	1:Mild	2:Moderate	3:Intense
CT (n = 20)	15% (3/20)	60% (12/20)	25% (5/20)	0% (0/20)
AT (n = 20)	25% (5/20)	65% (13/20)	10% (2/20)	0% (0/20)

## DISCUSSION

In the current study, there was no significant difference between the 60-min success rates of the CT versus the AT at any of the three teeth examined. Furthermore, Takasugi et al. reported success rates of 60% for the AT using FP and 62% for the AT using EL for the first molar [3]. This suggests that the AT is equally as effective as the CT as a method of anesthesia, even when using EL rather than FP.

The anesthetic administered during infiltration anesthesia infiltrates the bone to reach the nerves, and is absorbed by the surrounding blood vessels at the same time. Reduced blood flow at the administration site thus prolongs the localization of the anesthetic, enhancing its effect and extending the duration of action. Therefore, a vasoconstrictor is added to most dental local anesthetics in order to reduce blood flow. Epinephrine acts on  $\alpha$  receptors causing vasoconstriction, but also stimulates  $\beta$  receptors to increase cardiac function. The dose of epinephrine given should therefore be as low as possible when administering local anesthesia for patients with circulatory disorders [6]. Felypressin is a vasopressin analog that constricts the blood vessels without affecting the heart and is therefore widely used for patients with circulatory disorders. However, its vasoconstrictive action is weak compared to that of epinephrine [4], so it prolongs the localization of anesthetic to a lesser extent. In infiltration anesthesia, the action of FP therefore appears later and lasts longer than that of EL, meaning that a double dose of EL is required to achieve the same duration of effect [7,8]. However, during mandibular foramen nerve block, anesthetic administered into the pterygomandibular space infiltrates the connective tissue to reach the inferior alveolar and lingual nerves. Since connective tissue is infiltrated more easily by anesthetic than bone, the use of a vasoconstrictor is less important. This may be the reason for the absence of significant differences between the success rates of the CT and AT.

Nordenram et al. [9] compared the administration of

FP and EL for infiltration anesthesia of the maxillary incisors. While EL had a longer duration of action on the tooth pulp, the duration of action of FP and EL on the lips was similar. Petersen et al. [10] also found that EL had a longer duration of action in infiltration anesthesia, but a similar duration to FP when used for nerve block. These findings show that the duration of action is not affected by the vasoconstrictor if the anesthetic is not required to infiltrate the bone. When Padfield [11] administered propitocaine and lidocaine to the skin of the forearms of volunteers and compared the results, he found that propitocaine had a significantly longer duration of action. In the present study, we found that the AT had a longer duration of action compared to that of the CT, which suggested that the duration of action of nerve block may be more strongly influenced by the properties of the specific anesthetic used than by those of the vasoconstrictor.

Although this experiment did not show a significant difference in pain upon anesthetic administration between the two groups, the results are nevertheless important. The AT used a fine, short needle, which induced less pain than that used in the CT. Since the majority of cases of vasovagal reaction or hyperventilation occur during the administration of local anesthesia, reducing the associated pain is important for preventing systemic complications.

One limitation of the current study is that we did not measure the anesthetic action on the lingual nerve. Anesthesia of the floor of the mouth and tongue is often essential for oral surgical treatments. Our results, however, do not show whether the AT has an equivalent success rate to that of the CT with respect to the lingual nerve. Another issue involves using patient reaction to an electric pulp stimulus as an indicator of the anesthetic effect, rather than investigating the anesthetic effect on dentine or bone. Clinical studies will be required in the future to confirm the overall value of the AT.

Our study suggests that the AT is a method of anesthesia with an equivalent success rate to that of the CT, but with a longer duration of action and less initial pain on injection.

**Funding:** None.

**Declaration of interest:** The authors declare that they have no competing interests.

## REFERENCES

---

1. Malamed SF. Handbook of Local Anesthesia. 4th ed. St. Louis, MO, Times-Mirror Co., Mosby. 1997, pp 232-5.
2. Jastak JT, Yagiela JA, Donaldson D. Local Anesthesia of the Oral Cavity. 1st ed. Philadelphia, PA, W.B. Saunders Co.. 1995, pp 283-4.
3. Takasugi Y, Furuya F, Moriya K, Okamoto Y. Clinical evaluation of inferior alveolar nerve block by injection into the pterygomandibular space anterior to the mandibular foramen. *Anesth Prog* 2000; 47: 125-9.
4. Sunada K, Nakamura K, Yamashiro M, Sumitomo M, Furuya H. Clinically safe dosage of felypressin for patients with essential hypertension. *Anesth Prog* 1996; 43: 108-15.
5. Satish SV, Shetty KP, Kilaru K, Bhargavi P, Reddy ES, Bellutgi A. Comparative evaluation of the efficacy of 2% lidocaine containing 1:200,000 epinephrine with and without hyaluronidase (75 IU) in patients with irreversible pulpitis. *J Endod* 2013; 39: 1116-8.
6. Malamed SF. Handbook of Local Anesthesia. 4th ed., St. Louis, MO, Times-Mirror Co., Mosby. 1997, pp 38-43.
7. Miyoshi T, Aida H, Kaneko Y. Comparative study on anesthetic potency of dental local anesthetics assessed by the jaw opening reflex in rabbits. *Anesth Prog* 2000; 47: 35-41.
8. Sasao M. In search for the ideal local anesthetic in dentistry. *J Japanese Dental Soc Anesthesiol* 2006; 34: 126. [In Japanese]
9. Nordenram Å, Danielsson K. Local anaesthesia in elderly patients. An experimental study of oral infiltration anaesthesia. *Swedish Dental J* 1990; 14: 19-24.
10. Petersen JK, Lück H, Kristensen F, Mikkelsen L. A comparison of four commonly used local analgesics. *Int J Oral Surg* 1977; 6: 51-9.
11. Padfield A. The intradermal local analgesic action of prilocaine. *Anaesthesia* 1967; 22: 556-61.