



: 1 1

2 3 4

가 ,

가

30

, 가

가

가

1

(recanalization) , 가

3 cc

가 298 IU/L ,

713 ng/ml,

CA 19-9가 >500 U/ml

(1).

30

, 가

가

가

가

가

가

1

, 9x5 cm

0.6 cm

가

30

가

가

, 2-3

가

(Fig. 1D).

가 8x6 cm

가

가

CT

가

가

(Fig.

1A),

CT

가

가

가

(Fig. 1B).

(multiplanar

reformation image)

(Fig. 1C).

CT

가

가

1
2
3
4

2005 4 18

2005 9 6

3 (2).

가

가

가

(3),

(4).

가

(5).

가

가

가



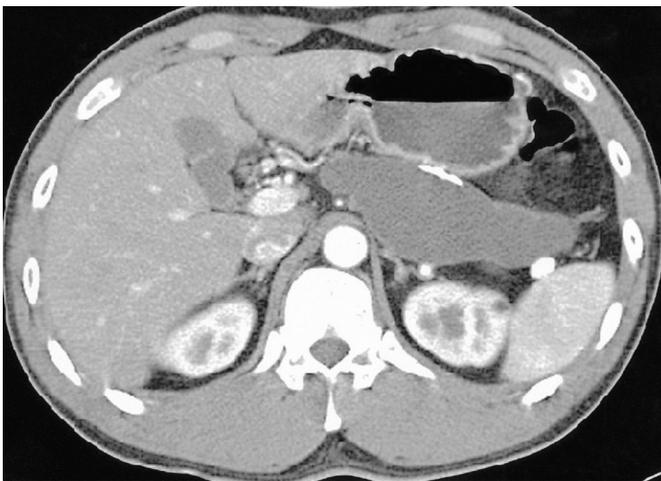

A



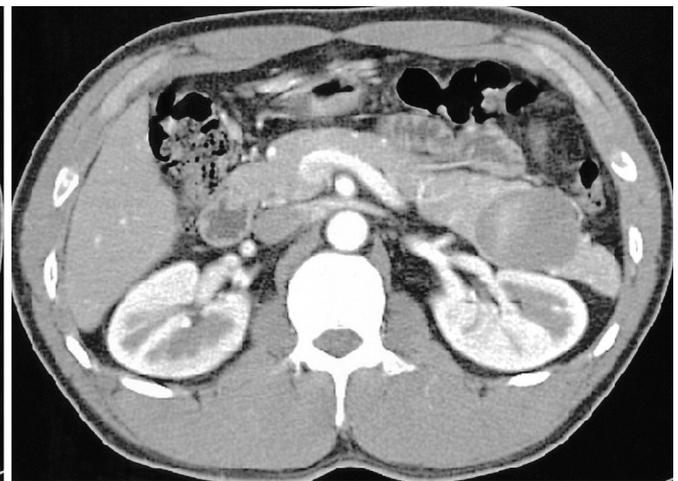

B



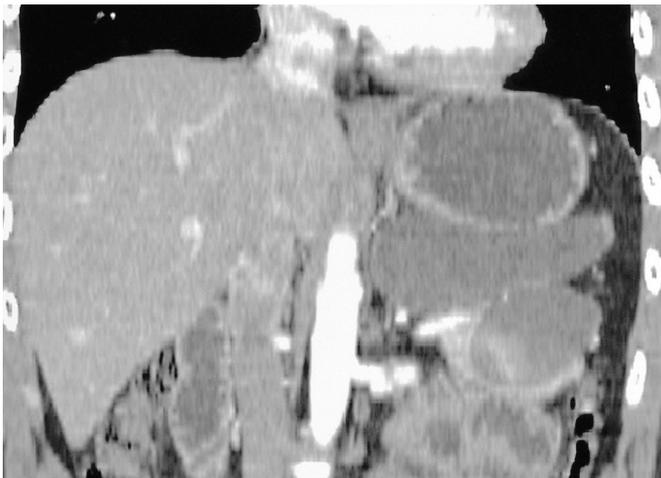

C



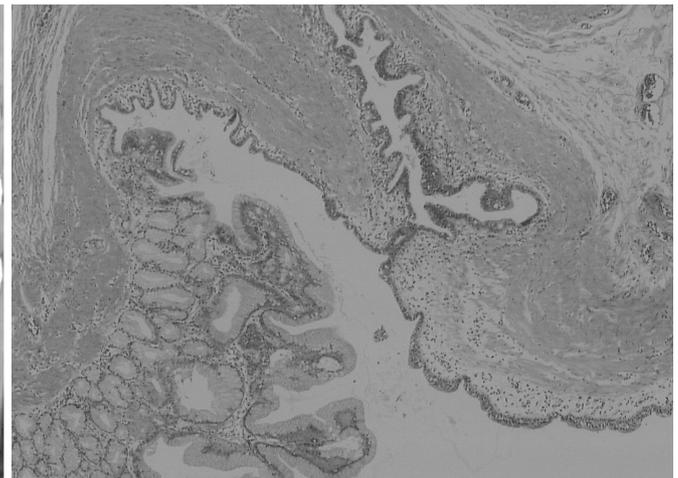

D

Fig. 1. A 30-year-old man with a foregut duplication cyst of the stomach in retroperitoneum, accompanied by a pancreatic pseudocyst.

A. Contrast-enhanced abdominal CT scan at the suprapancreatic level demonstrates a large cystic mass located in posteroinferior aspect of the stomach, along the superior portion of the pancreas. It has focal linear calcification in the anterior wall.

B. Contrast-enhanced abdominal CT scan, caudal to (A), depicts an another round cystic mass in the pancreatic tail. It contains internal high attenuation.

C. Multiplanar reformation (MPR) image shows that two masses are abutted closely in some portion.

D. Photomicrographs of the suprapancreatic cystic mass. Transitional area of pseudostratified ciliated columnar epithelium to gastric mucosa is depicted (H and E, × 40).

가 (6).

가 5 7

가 가

가 (laryngotracheal outgrowth)

가

(detached outpouching)

가

가

(7).

가
CT MRI

(double layered wall)

, 50%

(8).

CT

가

(9).

가

가

- 99 m

가

, 17 - 36%

(10),

75%

가

가

CT 가 가 가

가 가

가

가

가

1. Gore RM, Levine RS, Lauffer I. *Textbook of gastrointestinal radiology*, Philadelphia: Saunders, vol 1 2000;595-597
2. Holcomb GW 3rd, Gheissar A, O'Neill JA, Shorter NA, Bishop HC. Surgical management of alimentary tract duplications. *Ann Surg* 1989;209:167-174
3. Pilcher CS, Bradley EL, Majmudar B. Enterogenous cyst of the pancreas. *Am J Gastroenterol* 1982;77:576-577
4. Johnston DW, Forde KA, Markowitz D, Green PH, Farman J, Markowitz M. Gastric duplication cyst communicating with the pancreatic duct: a rare cause of recurrent abdominal pain. *Surgery* 1991;109:97-100
5. Maroko I, Hirsch M, Sharon N, Benharroch D. Calcified mediastinal enterogenous cyst. *Gastrointest Radiol* 1984;9:105-106
6. Kim DH, Kim JS, Nam ES, Shin HS. Foregut duplication cyst of the stomach. *Pathol Int* 2002;50:142-155
7. Gensler S, Seidenberg B, Rifkin H, Rubinstein BM. Ciliated lined intramural cyst of the stomach: case report and suggested embryogenesis. *Ann Surg* 1966;163:954-956
8. Barr LL, Hayden CK, Jr, Stansberry SD, Swischuk LE. Enteric duplication cysts in children: are their ultrasonographic wall characteristics diagnostic? *Pediatr Radiol* 1990;20:326-328
9. Takiff H, Brems JJ, Elliott ML. Calcified retroperitoneal enteric duplication cyst. *Am J Gastroenterol* 1993;88:470-471
10. Royal SA, Hedlund GL, Kelly DR. Ileal duplication cyst. *AJR Am J Roentgenol* 1994;163:98

A Retroperitoneal Foregut Duplication Cyst: A Case Report¹

Yong Woon Kim, M.D., Jin Hee Lee, M.D., Kyung Hwan Byun, M.D., Byung Ki Kim, M.D.,
Kyung Sik Sohn, M.D., Se Kook Kee, M.D.², Jin Min Jeon, M.D.³, Young Kook Yun, M.D.⁴

¹Department of Diagnostic Radiology, College of Medicine, Pochon CHA University, Kumi CHA Hospital

²Department of General Surgery, College of Medicine, Pochon CHA University, Kumi CHA Hospital

³Department of Pathology, College of Medicine, Pochon CHA University, Kumi CHA Hospital

⁴Department of General Surgery, College of Medicine, Kyungpook National University

Retroperitoneal foregut duplication cyst is an extremely rare congenital malformation. Pathologically, this lesion contains both gastric mucosa and respiratory type mucosa; radiologically, it is often challenging to differentiate it from the other cystic neoplasms that present a similar appearance. We report here on a case of retroperitoneal foregut duplication cyst that was lined by both gastric and pseudostratified ciliated columnar epithelium, and it was also accompanied by a pancreatic pseudocyst. Initially, it presented with peripancreatic and intrapancreatic cystic masses in an asymptomatic 30-year-old man, and this man has since undergone surgical resection.

Index words : Retroperitoneal space, neoplasms
Retroperitoneal space, CT

Address reprint requests to : Kyung Hwan Byun, M.D., Department of Diagnostic Radiology, Pochon CHA University, College of Medicine,
Kumi CHA Hospital, 855 Hyungok dong, Kumi 730-040, Korea.
Tel. 82-54-450-9733 Fax. 82-54-450-9740 E-mail: khbyun8092@hananet.net