

가 : 1

가
가 가 3

(1). 가 Swan - Ganz catheter
(2,
3). 가
(4, 5).
가 가 3

1
63 3
S. aureus, Streptococcus 가 가
Rasmussen aneurysm
가
(2).
10 - 30%

CT
(Fig. 1). CT
가
(6).

60/50 mmHg
가
8 CT 3 cm
CT
(Figs. 2A, B). 3
가 (Fig. 2C). CT
가
가
3 (Fig. 3).
CT



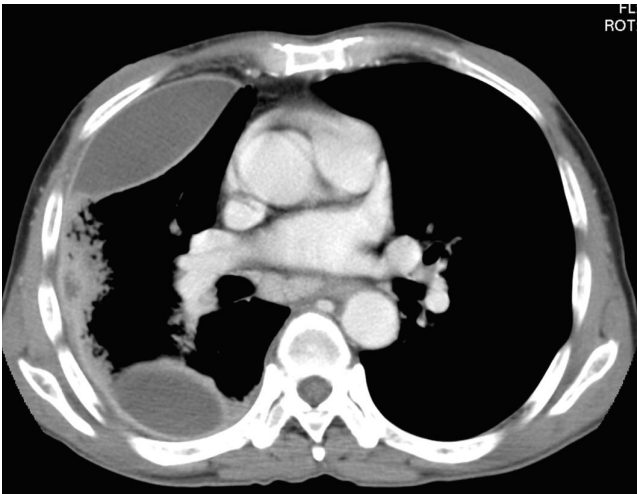

Fig. 1. Intial CT scan shows multiloculated empyema in the right hemithorax.



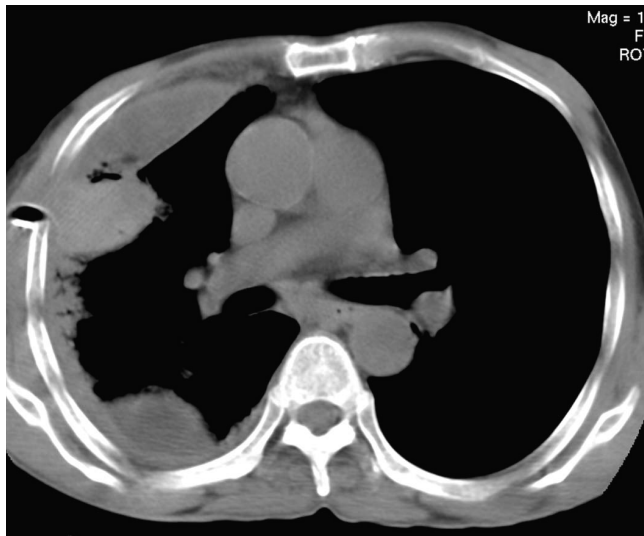

A



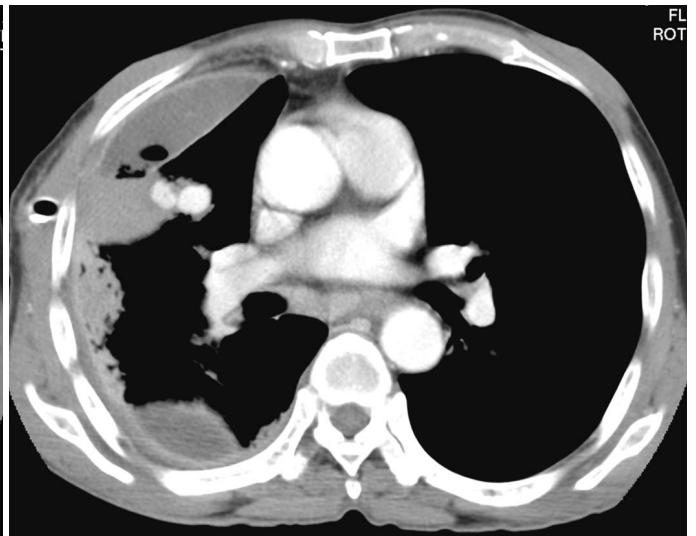

B



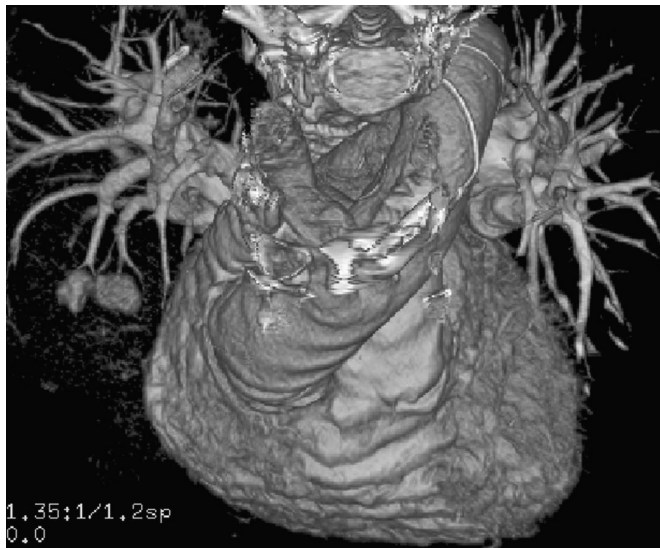

C

Fig. 2. CT scans obtained 10 days after chest tube insertion.
A. Precontrast CT scan shows 3 cm-sized high-attenuation hematoma (arrowheads) around the inserted chest tube (arrow).
B. Postcontrast scan shows two enhancing round nodules beside hematoma.
C. Three-dimensional image shows two small aneurysmal sacs.

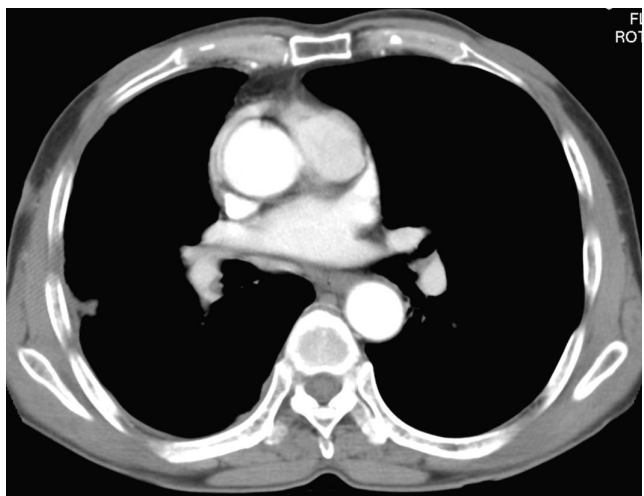

Fig. 3. CT scan obtained 3 months later shows complete spontaneous resolution of the previous pseudoaneurysm.

, Podbielski (1) (lingular segment) 가 .
 . Jaillard (7) 가
 가 가 가
 가 가 가
 CT . CT
 (2). 가
 가 가 가
 CT .

1. Podbielski FJ, Wiesman IM, Yaghamai B, Owens CA, Benedetti E, Massad MG. Pulmonary artery pseudoaneurysm after tube thoracostomy. *Ann Thorac Surg* 1997;64:1478-80
2. Remy-Jardin M, Remy J. Spiral CT angiography of the pulmonary circulation. *Radiology* 1999;212:615-636
3. Ferretti GR, Thony F, Link KM, Durand M, Wollschlager K, Bin D, et al. False aneurysm of the pulmonary artery induced by a Swan-Ganz catheter: clinical presentation and radiologic management. *AJR Am J Roentgenol* 1996;167:941-945
4. de Jonge I, Vahl A, van der Hulst V. Coil embolization of a left pulmonary artery pseudoaneurysm after penetrating injury. *J Endovasc Ther* 2003;10:681-683
5. You CK, Whatley GS. Swan-Ganz catheter-induced pulmonary artery pseudoaneurysm: a case of complete resolution without intervention. *Can J Surg* 1994;37:420-424
6. Baldt MM, Bankier AA, Germann PS, Poschl GP, Skrbensky GT, Herold CJ. Complications after emergency tube thoracostomy: assessment with CT. *Radiology* 1995;195:539-543
7. Jailard SM, Tremblay A, Conti M, Wurtz AJ. Uncommon complications during chest tube placement. *Intensive Care Med* 2002;28:812-813

J Korean Radiol Soc 2005;52:343 - 345

Spontaneous Resolution of Pulmonary Artery Pseudoaneurysm after Tube Thoracostomy¹

Young Tong Kim, M.D.

¹*Department of Diagnostic Radiology, Chunan Hospital, Soonchunhyang University*

Pseudoaneurysm of the pulmonary artery is a rare complication occurring after tube thoracostomy. We report here on a case that displayed spontaneously resolution of a pulmonary artery pseudoaneurysm after tube thoracostomy.

Index words : Pulmonary artery
Pseudoaneurysm
Tube thoracostomy

Address reprint requests to : Young Tong Kim, M.D., Department of Radiology, Chunan hospital, Soonchunhyang University,
23-20 Bongmyung-dong, Chunan 330-721, Korea.
Tel. 82-41-570-3515 Fax. 82-41-579-9026