



iMRI

Investigative
Magnetic
Resonance
Imaging

Case Report

Received: March 4, 2015
Revised: April 13, 2015
Accepted: May 19, 2015

Correspondence to:
Sun Kyoung You, M.D.
Department of Radiology,
Chungnam National University
Hospital, 282 Munhwa-ro, Jung-
gu, Daejeon 301-721, Korea.
Tel. +82-42-220-8108
Fax. +82-42-253-0061
Email: sunkyou@cnuh.co.kr

This is an Open Access article distributed under the terms of the Creative Commons Attribution Non-Commercial License (<http://creativecommons.org/licenses/by-nc/3.0/>) which permits unrestricted non-commercial use, distribution, and reproduction in any medium, provided the original work is properly cited.

Copyright © 2015 Korean Society of Magnetic Resonance in Medicine (KSMRM)

Lack of Myelination in the Anterior Limbs of the Internal Capsule Associated with Cri-du-Chat Syndrome: Case Report

Hyo Jin Lee¹, Sun Kyoung You¹, So Mi Lee², Hyun-Hae Cho²

¹Department of Radiology, Chungnam National University Hospital, Daejeon, Korea

²Department of Radiology, Seoul National University Children's Hospital, Seoul, Korea

A 21-month-old girl with cri-du-chat syndrome in conjunction with developmental delay underwent brain magnetic resonance imaging (MRI). The MRI showed hypoplasia of the brain stem, a normal cerebellum, thinning of the corpus callosum, and a lack of myelination in both anterior limbs of the internal capsule. She also had neonatal bilateral subependymal cysts. We believe that the symmetrical lack of myelination in both anterior limbs of the internal capsule could be a diagnostic clue of cri-du-chat syndrome.

Keywords: Cri-du-chat syndrome; Myelination; Hypoplasia of the brain stem; Magnetic resonance imaging; Subependymal cyst

INTRODUCTION

Cri-du-chat syndrome is caused by the total or partial deletion of the short arm of chromosome 5, and thus is also known as 5p-syndrome (1). The characteristic clinical features of cri-du-chat syndrome include high-pitched crying, microcephaly, facial dysmorphism, mental retardation, and developmental delay. However, high-pitched crying, one of the most characteristic features, usually disappears 1-2 years after birth. Here, we report the MRI findings of a girl with cri-du-chat syndrome and a review of the current literature.

CASE REPORT

The patient was a female infant born at 38^{2/7} weeks gestation by normal spontaneous vaginal delivery, with a birth weight of 3060 g. No significant anomalies were detected during the prenatal ultrasonography (US). She had initially been admitted to the neonatal intensive care unit the day after she was born for evaluation of oxygen desaturation during bottle-feeding. On admission, she showed high-pitched crying and abnormal facial morphology, including hypertelorism and mandibular retrognathia, which were characteristic of cri-du-chat syndrome. Cranial US on admission showed subependymal cysts at the caudothalamic groove on both sides (Fig. 1). An atrial septal

defect was also detected on echocardiography at the time of admission. Ten days after admission, chromosome analysis revealed 46,XX,del (5) (p15.1), and the diagnosis of cri-du-chat syndrome was confirmed. At 3 months, the subependymal cysts were no longer visible on cranial US. On the basis of the Bayley Scales of Infant Development (second edition; BSID II), she was diagnosed with developmental delay and enrolled in a rehabilitation program at our hospital. Brain MRI at the age of 21 months revealed hypoplasia of the brain stem, a normal cerebellum, thinning

of the corpus callosum, and a lack of myelination in both anterior limbs of the internal capsule (Fig. 1). Except for the anterior limbs of the internal capsule, myelination of white matter in the cerebral and cerebellar hemispheres was within normal limits.

DISCUSSION

Since cri-du-chat syndrome was first described by Lejeune

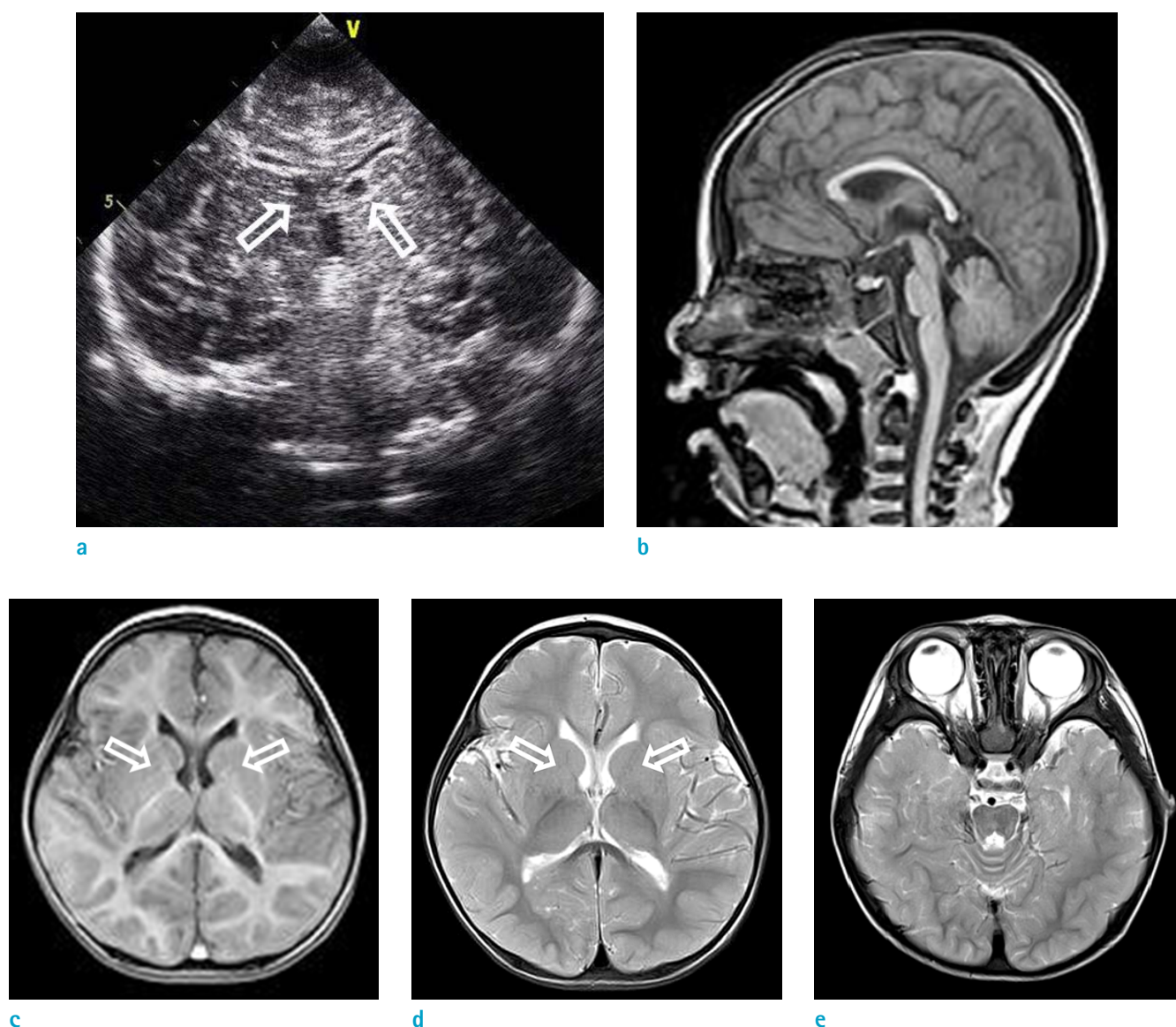

Fig. 1. Neuroradiological findings of a female child with cri-du-chat syndrome. (a) Coronal cranial US on the second day after birth shows subependymal cysts (arrows). Sagittal, axial T1-weighted (b, c) and axial T2-weighted images (d, e) obtained at 21 months showing hypoplasia of the brain stem, a normal cerebellum, thinning of the corpus callosum, and lack of myelination in in both anterior limbs of the internal capsule (arrows).

et al. (2), a few radiological findings of this condition have been reported (1, 3-7). The majority of reported cases have shown hypoplasia of the brain stem, mainly involving the pons, as an associated finding of cri-du-chat syndrome (3-5). Other findings included atrophic middle cerebellar peduncles, atrophic cerebellar white matter, cerebellar (or vermian) hypoplasia, thinning (or dysgenesis) of the corpus callosum, reduced myelination in anterior limbs of the internal capsule, and mega cisterna magna. Similar to previous reports, in our patient, MRI at 21 months showed hypoplasia of the brain stem and thinning of the corpus callosum (3-6). Thus far, reduced myelination in both anterior limbs of the internal capsule has only been reported in a 16-month-old girl who presented with brain stem hypoplasia, mild thinning of the corpus callosum, and mega cisterna magna (5). We suggest that the lack of myelination in the anterior limbs of the internal capsule could be considered one of the radiological findings associated with cri-du-chat syndrome. However, we currently do not have an explanation for this finding, and were unable to find any literature reporting an association between myelination of white matter and cri-du-chat syndrome. We hypothesize that decreased myelination in the anterior limbs of the internal capsule plays a role in the developmental delay associated with cri-du-chat syndrome. However, further study is needed to explain the clinical significance of this finding.

In addition, our patient exhibited bilateral subependymal cysts 2 days after birth. To our knowledge, an association of neonatal subependymal cysts with cri-du-chat syndrome has not been reported. There have been a few reported cases of cri-du-chat syndrome diagnosed antenatally, owing to the presence of choroid plexus cysts and other abnormal findings, such as cerebellar hypoplasia, nasal bone

hypoplasia, or nuchal skin edema (8).

In conclusion, we report the radiological findings of a patient with cri-du-chat syndrome. We believe that these radiological findings, specifically brain MRI, could be a diagnostic clue for cri-du-chat syndrome in children with or without characteristic clinical features of this condition.

REFERENCES

1. Rodriguez-Caballero A, Torres-Lagares D, Rodriguez-Perez A, Serrera-Figallo MA, Hernandez-Guisado JM, Machuca-Portillo G. Cri du chat syndrome: a critical review. *Med Oral Patol Oral Cir Bucal* 2010;15:e473-478
2. Lejeune J, Lafourcade J, Berger R, et al. 3 cases of partial deletion of the short arm of a 5 chromosome. *C R Hebd Seances Acad Sci* 1963;257:3098-3102
3. Ninchoji T, Takanashi J. Pontine hypoplasia in 5p-syndrome: a key MRI finding for a diagnosis. *Brain Dev* 2010;32:571-573
4. Uzunhan TA, Sayinbatur B, Caliskan M, Sahin A, Aydin K. A clue in the diagnosis of Cri-du-chat syndrome: Pontine hypoplasia. *Ann Indian Acad Neurol* 2014;17:209-210
5. Hong JH, Lee HY, Lim MK, et al. Brain stem hypoplasia associated with Cri-du-Chat syndrome. *Korean J Radiol* 2013;14:960-962
6. Tamraz J, Rethore M, Lejeune J, et al. Brain morphometry using MRI in cri-du-chat syndrome. Report of seven cases with review of the literature. *Ann Genet* 1993;36:75-87
7. De Michele G, Presta M, Di Salle F, et al. Cerebellar vermian hypoplasia in a case of cri-du-chat syndrome. *Acta Neurol (Napoli)* 1993;15:92-96
8. Teoh XH, Tan TY, Chow KK, Lee IW. Prenatal diagnosis of cri-du-chat syndrome: importance of ultrasonographical markers. *Singapore Med J* 2009;50:e181-184