



# Study of frontal and ethmoid sinus of sinonasal complex along with olfactory fossa: anatomical considerations for endoscopic sinus surgery

Kusum R Gandhi, Sumit Tulshidas Patil, Brijesh Kumar, Manmohan Patel, Prashant Chaware

Department of Anatomy, All India Institute of Medical Sciences, Bhopal, India

**Abstract:** The Functional endoscopic sinus surgery through transnasal approach is a common modality of treatment for disorders of the nasal cavity, paranasal air sinuses as well as cranial cavity. The olfactory fossa (OF) is located along the superior aspect of cribriform plate which varies in shape and depth. This variable measurement of the depth of OF is mostly responsible for greater risk of intracranial infiltration during endoscopic procedures in and around the nasal cavity. The morphology of frontal and ethmoid sinus (ES) vary from simple to complex. This cadaveric study is planned to improve the ability of the otolaryngologist, radiologist to understand the possible morphological variations and plan steps of less invasive “precision surgery” to have a safe and complication free procedures. A total of 37 human head regions were included in the study. For classification of OF, Modified Kero’s classification was used. The size, shape and cells of frontal and ES were noted. We found, type II (60.8%) OF was more common followed by type I (29.7%) than type III (9.5%). The shape of frontal sinus was comma shaped (55.4%) followed by oval (18.9%) than irregular (16.2%). Most common two cells type of ES was seen in 50.0% of both anterior and posterior ES. Out of 74 ES, 8.1% of Onodi cells and 14.9% of agger nasi cells were seen.

**Key words:** Cribriform plate, Frontal sinus, Ethmoid sinus, Paranasal sinuses, Nasal cavity, Ethmoid bone

Received November 16, 2022; Revised December 23, 2022; Accepted December 28, 2022


## Introduction

Functional endoscopic sinus surgery through transnasal approach is a common modality of treatment for disorders of the nasal cavity, paranasal sinuses as well as cranial cavity [1]. The variations in morphology of the paranasal sinuses may alter the results during minimally invasive procedures and therefore anatomical considerations of ethmoid sinus (ES) were reported as early as in 1929 by great Mosher that ‘If the ES were placed in any other part of the body, it would

be an insignificant and harmless collection of bony cells. In the place where nature has put it, it has major relationships so diseases and surgery of the labyrinth often lead to tragedy. Any surgery in this region should be simple but has proven one of the easiest ways to harm a patient’ [2].

The ethmoid bone has a delicate cribriform plate, which separates the nasal cavity from the anterior cranial fossa and is the thinnest most variable part of the cranial base. The olfactory fossa (OF) is located along the superior aspect of cribriform plate which varies in shape and depth. This variable measurement of the depth of OF or the height of ethmoid roof is mostly responsible for a greater risk of intracranial infiltration during endoscopic procedures in and around the nasal cavity [3-5]. Previous authors and Kero’s described high risk cases where the depth of OF was between 7–16 mm and categorized them as type III category on paranasal sinus CT scans. Further, currently there is limited research on

## Corresponding author:

Sumit Tulshidas Patil 

Department of Anatomy, All India Institute of Medical Sciences, Bhopal 462020, India

E-mail: dr.sumitpatil122@gmail.com

Copyright © 2023. Anatomy & Cell Biology

This is an Open Access article distributed under the terms of the Creative Commons Attribution Non-Commercial License (<http://creativecommons.org/licenses/by-nc/4.0/>) which permits unrestricted non-commercial use, distribution, and reproduction in any medium, provided the original work is properly cited.

measurements of OF [5-7].

The morphology of frontal and ES and frontoethmoid recess vary from simple to complex. The frontal sinus (FS) is located in the bone of the same name, posterior to the superciliary arches, and drains through frontonasal duct to ethmoid infundibulum which opens into the semilunar hiatus of middle nasal meatus. The size of FS is directly related to prevalence of sinusitis. The medium and larger FS are more prone to infection in comparison to smaller FS. These are the only paranasal sinuses that are absent at birth, and usually, these sinuses do not extend up into the frontal bone until the age of six years. As the left and right FS develop independently, a significant asymmetry between FS can be observed in the same individual [8]. The ES are the only paranasal air sinuses that are formed of multiple thin walled cavities in the ethmoid labyrinth. Clinically the ES are categorized into anterior and posterior groups on each side by a tortuous barrier [9]. Although, there is continuous progress in three-dimensional imaging techniques during past two decades but with lack of necessary depth of perception [3-6]. This cadaveric study is planned to improve the ability of the otolaryngologist, radiologist, and anatomist to understand the possible morphological variations and plan steps of less invasive “precision surgery” to have a safe and complication free procedures and communicate these complexities when

teaching or reporting outcomes.

## Materials and Methods

The study was carried out on 37 cadavers available in the department of Anatomy, AIIMS Bhopal, India. Permission through letter number IHEC-LOP/2018/IM0175 from the Institutional Ethical Committee of AIIMS, Bhopal was taken before starting the project. The cadavers were fixed in 10% neutral formalin and were partially dissected by medical students. The anatomic specimens belonged to subjects with an age range from 31 to 80 years (mean age, 63 years). All cadavers included were free of any gross signs of nasal and paranasal sinus deformity. The specimens with pathological appearances such as deformity, fracture, cysts, or tumors were excluded from the study.

## OF

In the selected head and neck specimens, the horizontal section was taken through a point 1 cm above the glabella anteriorly, and the external occipital protuberance posteriorly. The brain was removed from anterior cranial cavity and the OF) was cleaned from any remaining tissue. The OF is located in the anteromedial part of anterior cranial fossa forming roof of the nasal cavity. Its floor is formed by the

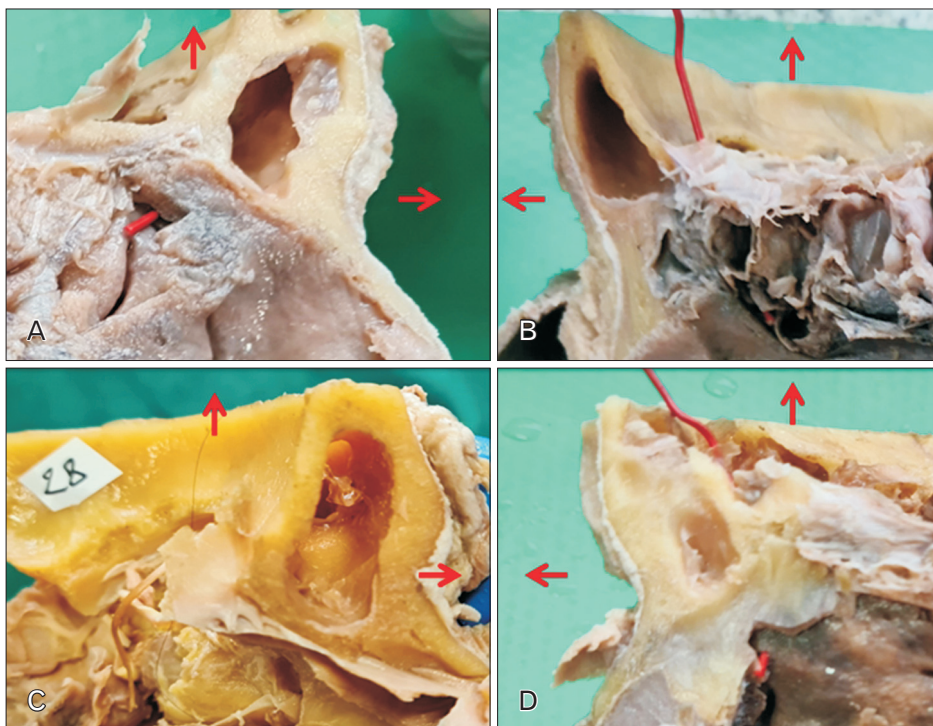

Fig. 1. Showing different shapes of the frontal sinus. (A) Irregular. (B) Comma shaped. (C) Oval. (D) Hypoplasia of frontal sinus. Horizontal arrows are directed towards the anterior aspect and upward arrows indicate a superior aspect of a specimen.

cribriform plate and lateral lamina of the ethmoid bone. The crista galli lies medially. The shape and dimensions of OF were noted. In present study, for classification of OF Modified Kero's classification was used. According to measurements of depth of OF, different groups were formed as Modified Keros type I (0–3.99 mm), Modified Keros type II (4–7.99 mm), Modified Kero's type III (8–16 mm) respectively.

## FS

After taking a sagittal section, deviation of the nasal septum was noted. The frequency of occurrence of FS in both horizontal and sagittal sections was noted. The presence of septa in FS was also observed. The orientation and morphology of FS septa was recorded. Then different dimensions, antero-posterior, transverse, and depth of FS were recorded with the help of a venier caliper to the nearest 0.1 mm. The shape of (FS) was noted in four categories absent, comma shaped, oval and irregular as shown in Fig. 1. Degree of pneumatization of FS was observed. It was graded as small, medium sized and large when medial 1/3, 2/3, and the whole of the orbital roof pneumatized respectively. FS drainage pathway was ascertained by passing a probe from the FS to the FS ostium and another from ES to ES ostium toward the frontal recess meticulously to explore and find the drainage pattern. After locating the drainage pattern of FS, the entire drainage

pathway of the FS was exposed by careful dissection.

## Ethmoid sinus

The middle and inferior nasal conchae along the lateral wall of the nasal cavity were dissected carefully to preserve the complex ES. The septa between the honey combed like anterior and posterior group of ES was identified and recorded. The number of cells on left and right side of anterior and posterior ES were recorded after confirming the drainage of each of the sinus cavity. We also noted the extensions of ES to adjoining region as the agger nasi cells and Onodi cells in the specimens.

## Results

### The OF

In the present study, asymmetric OF between the right and left sides were found in all 37 specimens. The incidence of type of OF in accordance with modified Kero's classification in present study is tabulated in Table 1. The most common type of OF was observed in 60.8% of specimens having depth 4–7.99 mm.

### Deviated nasal septum (DNS)

We found that DNS was a common variant seen in 33 cases (89.2%). The nasal septum was deviated to left side in 19 (57.6%) and in 14 (42.4%) cases towards right side.

### The morphological variations of FS

The FS was found well developed in 67 sides out of 74 FS studied. The FS was observed to be small size in 46 sides (62.2%), medium in 14 (18.9%) and large in 7 (9.5%) sides and absent in 7 (9.5%) sides. In 3 specimens FS was absent bilaterally.

**Table 1.** Incidences of type of OF in accordance with Modified Kero's classification

No.	Modified Keros classification of OF (mm)	Frequency right & left side (n=74)	Percentage (%)
1	I (0.1–3.99)	12 right & 10 left side=22	29.7
2	II (4–7.99)	20 right and 25 left side=45	60.8
3	III (8–16)	5 right & 2 left side=7	9.5

OF, olfactory fossa.



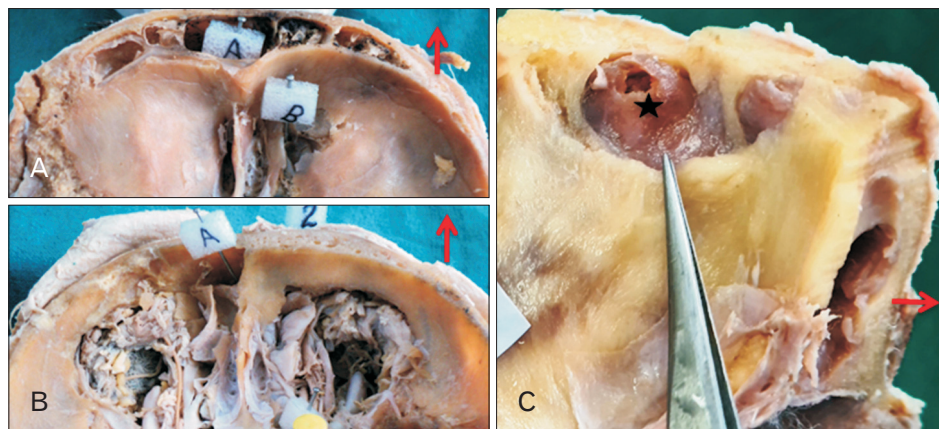

**Fig. 2.** Showing frontal sinus (A) Eccentric septa inside the frontal sinus. (B) Aplasia of frontal sinus on right side marked by 2. (C) Irregular frontal sinus with lateral expansion in roof of orbit marked by a star. Arrow in the figure is directed to indicate anterior aspect of the specimen.



ally & in one it was unilaterally absent on right side as shown in Fig. 2B.

The shape of FS was noted in four categories as absent, comma shaped, oval and irregular and shown as in Table 2. The most common shape was comma shaped found in 55.4% of cases. The mean antero-posterior 2.9 cm and transverse 4.9 cm dimensions and depth 4.9 cm of FS was observed and details of these dimensions along with range is shown in Table 3. There was no significant difference between the median (interquartile range) value of the dimensions on the right and left side of the available cadaveric specimens by Mann Whitney U-test. Intra sinus septa were observed in 30 (44.8%) FS out of well developed 67 FS. Eccentric septa as shown in Fig. 2A were more common and seen in 26 (38.8%) FS while central septa in 4 (6.0%) sinus only.

### The morphological variations of ES

In the meticulously dissected specimens, macroscopically we found one to seven cells of ES, some of them were incompletely divided by bony septa. The roof of the ethmoid labyrinth is mainly formed by the orbital part of the frontal bone, which separates the ethmoid cells from the anterior cranial fossa and its contents. The ES was present in all 74 (37 right

and 37 left sides) specimens and distribution of their overall number and sub stratification into anterior and posterior ethmoid cells were shown in Table 4 across the side (right/left) of the specimens. We observed the agger nasi cells and Onodi cells in the specimens as shown in Fig. 3. There were 6 (8.1%) Onodi cells present and 11 (14.9%) agger nasi cells. There was no retro maxillary extension observed on either side.

## Discussion

Functional endoscopic sinus surgical procedures on one hand enhanced the outcomes of surgery in and around paranasal air sinuses for almost three decades and on the other side has also made it essential to have precise knowledge about the anatomy of paranasal air sinuses and floor of anterior cranial fossa [1, 3, 5]. The depth of OF was studied extensively by Kero's P. The author categorized the OF into three categories where the depth of the OF was estimated as type 1 (1–3 mm), type 2 (4–7 mm), and type 3 (8–16 mm) [6]. We found that in the original Kero's classification the measurements between 0–0.9, 3.1–3.9, and 7.1–7.9 mm were difficult to classify in given types and there was a breach of almost 0.99 mm between the mentioned first, second and third categories. To maintain the continuity in measurements of the depth of OF, this Modified Kero's classification is proposed and applied in the present study. The Modified Kero's classification was applied and measurements were grouped as modified Keros type I (0–3.99 mm), type II (4–7.99 mm), type III (8–16 mm) respectively. In Kero's study, Type I was

**Table 2.** Different shapes of frontal sinus

No.	Shape	Incidences (n=74)
1	Absent	7 (9.5)
2	Comma shaped	41 (55.4)
3	Oval	14 (18.9)
4	Irregular	12 (16.2)

Values are presented as number (%).

**Table 3.** Descriptive summary of various mean dimensions with range in cm of the frontal sinus

Characteristic	Overall (n=67)	Right (n=33)	Left (n=34)	P-value
Anteroposterior	2.9 (2.7–3.6)	3.2 (2.6–6.9)	2.9 (2.7–3.3)	0.50
Transverse	4.9 (4.5–6.2)	4.9 (4.7–8.2)	4.9 (4.4–5.5)	0.40
Depth	4.9 (3.7–5.3)	5.0 (3.6–7.4)	4.3 (3.8–4.9)	0.30

Values are presented as median (interquartile range).

**Table 4.** Descriptive summary of ethmoid cells and its sub types across the specimens

No. cells	Anterior ES			Posterior ES		
	Right	Left	Total (n=74)	Right	Left	Total (n=74)
1	11	3	14 (18.9)	4	8	12 (16.2)
2	19	18	37 (50.0)	27	13	40 (54.1)
3	7	10	17 (23.0)	6	10	16 (21.6)
4	0	3	3 (4.1)	0	6	6 (8.1)
5	0	3	3 (4.1)	0	0	0

Values are presented as number only or number (%). ES, ethmoid sinus.



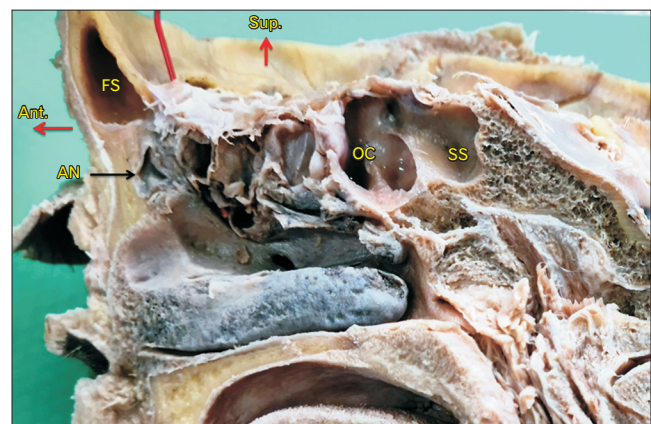

**Fig. 3.** Sagittal section of head for paranasal sinus. AN, agger nasi cell; FS, frontal sinus; OC, onodi cell; SS, sphenoid sinus; Ant., anterior; Sup., superior. Aspect of specimen are indicated by red arrows.

**Table 5.** Kero's classification among different studies from various parts of the globe

Author	Country	Kero's I	Kero's II	Kero's III
This study	India	29.7	60.8	9.5
Elwany et al. [10]	Egypt	42.5	56.8	0.7
Kaplanoglu et al. [11]	Turkey	13.4	76.1	10.5
Sahin et al. [12]	Turkey	10.0	61.0	29.0
Solares et al. [13]	USA	83	15	2
Sauza et al. [14]	Brazil	26.3	73.3	0.5
Bista et al. [15]	Nepal	86	12	2
Basak et al. [16]	Turkey	14	58	28

described in 26.3% of population, versus 29.7% in our study. Keros Type II OF described in 73.3% of the population, versus 60.8% in this study. The OF of Keros III was described in 0.5% of the population, versus 9.5% in our study. Almushayti et al. [4] also found the type II category as the most common followed by type I then type III. Few authors reported that type one was the most common followed by type two then type three [7, 10, 11]. This significant difference in the result between the present study and the previous ones may be attributed to the difference in the populations, and variation in techniques of measurement (radiographic CT study versus cadaveric specimen) and variation in grouping the measurements into different types. In Table 5 we have compared the results of Kero's classification by various authors from different countries [10-16].

An absence of pneumatization in the frontal bone results in FS aplasia. Bilateral absence of the FS has been reported in 2% to 33%, whereas the incidence of a unilateral absence had been reported to be between 0.8% and 7.4% [17-19]. In the present study absence of FS is observed in 9.46% cases. Krogman [20] had observed its absence in 5% adults, while Gulisano et al. [21] observed its absence in 24.7% of the cases. Ozdemir et al. [22] found frontal sinusitis more common in medium and large FS which we encountered in 19% and 9.5% of specimens respectively.

Agger nasi cell is the anterior most ethmoid air cell, located below the FS forming a significant part of the anterior wall of the frontal recess. Agger nasi cells may impinge upon the FS drainage tract, extending infero-laterally to lacrimal fossa and located antero-superior to the hiatus semilunaris. AN incidence was reported at different rates in different studies. Kayalioglu et al. [23] reported AN incidence as 7.8%. In contrast, in another study, Bradley and Kountakis [24] reported this incidence very high, 93%. Özdemir and Arslan [22] found the incidence of AN cells was 51.9%, and bilateral AN cells 25.2%. We found 14.8% agger nasi cells during the

study.

The anatomical variation of posterior most ethmoid cells is called Onodi cells (spheno-ethmoid cells), seen extending posterior, lateral and superior to the sphenoid sinus, medial to the optic nerve. Extensive pneumatization can expose the circumference of optic nerve, surrounded by air spaces. In presence of Onodi cell, both the internal carotid artery and optic nerve may be exposed within the posterior ethmoid cells and result in most serious surgical complications. Driben et al. [25] noted the prevalence of Onodi cell in 39% on endoscopic examination in cadavers vs. 7% on an axial view of CT scans. Weinberger et al. [26] informed that the prevalence of the Onodi cell was 14% on endoscopic examination in cadavers versus 8% on a coronal view of CT scans. Arslan et al. [27], studied CT scans using two views (axial and coronal) and reported prevalence as 12%. Yeoh et al. [28] and Thanaviratananich et al. [29] found the prevalence as 51% (95% CI: 41.4–60.5) and 60% (95% CI: 47.9–71.0) respectively on endoscopic examinations of the posterior ES. In our study, we found 8% Onodi cells.

In conclusion, an attempt has been made to identify and reclassify the depth of OF as modified Kero's classification as few dimensions were ignored in original Kero's classification. Study of different shapes, dimensions, septa in FS and number of cells along with Onodi cell and agger nasi cell of ES presented in study provide more precise information.

## ORCID

Kusum R Gandhi:

<https://orcid.org/0000-0001-6349-8035>

Sumit Tulshidas Patil:

<https://orcid.org/0000-0002-1810-9077>

Brijesh Kumar: <https://orcid.org/0000-0002-8459-1439>

Manmohan Patel: <https://orcid.org/0000-0002-8790-527X>

Prashant Chaware: <https://orcid.org/0000-0001-9943-5108>

## Author Contributions

Conceptualization: KRG. Data acquisition: KRG, MP. Data analysis or interpretation: KRG, STP, BK. Drafting of the manuscript: KRG, STP, PC. Critical revision of the manuscript: STP. Approval of the final version of the manuscript: all authors.

## Conflicts of Interest

No potential conflict of interest relevant to this article was reported.

## Funding

None.

## References

- Rontal M, Rontal E. Studying whole-mounted sections of the paranasal sinuses to understand the complications of endoscopic sinus surgery. *Laryngoscope* 1991;101(4 Pt 1):361-6.
- Mosher HP. LXXII. Symposium on the ethmoid: the surgical anatomy of the ethmoidal labyrinth. *Ann Otol Rhinol Laryngol* 1929;38:869-901.
- Zinreich S, Kuhn F, London NR, Kennedy D, Solaiyappan M, Hosemann W. 3D CT stereoscopic imaging: an improved anatomical understanding of the anterior ethmoid sinus and frontal sinus drainage pathway. *Rhinol Online* 2020;3:202-20.
- Almushayti ZA, Almutairi AN, Almushayti MA, Alzeadi HS, Alfadhel EA, AlSamani AN. Evaluation of the Keros classification of olfactory fossa by CT scan in Qassim region. *Cureus* 2022;14:e22378.
- Vaid S, Vaid N. Normal anatomy and anatomic variants of the paranasal sinuses on computed tomography. *Neuroimaging Clin N Am* 2015;25:527-48.
- Keros P. [On the practical value of differences in the level of the lamina cribrosa of the ethmoid]. *Z Laryngol Rhinol Otol* 1962;41:809-13. German.
- V AM, Santosh B. A study of clinical significance of the depth of olfactory fossa in patients undergoing endoscopic sinus surgery. *Indian J Otolaryngol Head Neck Surg* 2017;69:514-22.
- Moore KL, Dalley AF, Agur AMR. Head: paranasal sinuses. In: Moore KL, Dalley AF, Agur AMR, editors. *Clinically Oriented Anatomy*. 7th ed. Wolters Kluwer/Lippincott Williams & Wilkins Health; 2013. p.960-4.
- Standring S. *Gray's anatomy: the anatomical basis of clinical practice*. 41st ed. Churchill Livingstone; 2016. p. 696-9.
- Elwany S, Medanni A, Eid M, Aly A, El-Daly A, Ammar SR. Radiological observations on the olfactory fossa and ethmoid roof. *J Laryngol Otol* 2010;124:1251-6.
- Kaplanoglu H, Kaplanoglu V, Dilli A, Toprak U, Hekimoğlu B. An analysis of the anatomic variations of the paranasal sinuses and ethmoid roof using computed tomography. *Eurasian J Med* 2013;45:115-25.
- Sahin C, Yilmaz YF, Titiz A, Ozcan M, Ozlugedik S, Unal A. Analysis of ethmoid roof and cranial base in Turkish population. *KBB BBC Dergisi* 2007;15:1-6.
- Solares CA, Lee WT, Batra PS, Citardi MJ. Lateral lamella of the cribriform plate: software-enabled computed tomographic analysis and its clinical relevance in skull base surgery. *Arch Otolaryngol Head Neck Surg* 2008;134:285-9.
- Souza SA, Souza MMA, Idagawa M, Wolosker AMB, Ajzen SA. Computed tomography assessment of the ethmoid roof: a relevant region at risk in endoscopic sinus surgery. *Radiol Bras* 2008;41:143-7.
- Bista M, Maharjan M, Kafle P, Shrestha S, KC T. Computed tomographic assessment of lateral lamella of cribriform plate and comparison of depth of olfactory fossa. *JNMA J Nepal Med Assoc* 2010;49:92-5.
- Başak S, Karaman CZ, Akdilli A, Mutlu C, Odabaşı O, Erpek G. Evaluation of some important anatomical variations and dangerous areas of the paranasal sinuses by CT for safer endonasal surgery. *Rhinology* 1998;36:162-7.
- Yüksel Aslier NG, Karabay N, Zeybek G, Keskinoglu P, Kiray A, Sütay S, Ecevit MC. The classification of frontal sinus pneumatization patterns by CT-based volumetry. *Surg Radiol Anat* 2016;38:923-30.
- Nikolova S, Toneva D, Georgiev I, Lazarov N. Digital radiomorphometric analysis of the frontal sinus and assessment of the relation between persistent metopic suture and frontal sinus development. *Am J Phys Anthropol* 2018;165:492-506.
- Çakur B, Sumbullu MA, Durna NB. Aplasia and agenesis of the frontal sinus in Turkish individuals: a retrospective study using dental volumetric tomography. *Int J Med Sci* 2011;8:278-82.
- Krogman WM. *The human skeleton in forensic medicine*. Thomas; 1962.
- Gulisano M, Pacini P, Orlandini GE. [Frontal sinus dimensions in relation to the cranial index: anatomo-radiologic findings]. *Boll Soc Ital Biol Sper* 1978;54:66-9. Italian.
- Özdemir A, Arslan S. Incidence of agger nasi and frontal cells and their relation to frontal sinusitis in a Turkish population: a CT study. *Anatomy* 2018;12:71-5.
- Kayalioglu G, Oyar O, Govsa F. Nasal cavity and paranasal sinus bony variations: a computed tomographic study. *Rhinology* 2000;38:108-13.
- Bradley DT, Kountakis SE. The role of agger nasi air cells in patients requiring revision endoscopic frontal sinus surgery. *Otolaryngol Head Neck Surg* 2004;131:525-7.
- Driben JS, Bolger WE, Robles HA, Cable B, Zinreich SJ. The reliability of computerized tomographic detection of the Onodi (Sphenothmoid) cell. *Am J Rhinol* 1998;12:105-11.
- Weinberger DG, Anand VK, Al-Rawi M, Cheng HJ, Messina AV. Surgical anatomy and variations of the Onodi cell. *Am J Rhinol* 1996;10:365-72.
- Arslan H, Aydinlioğlu A, Bozkurt M, Egeli E. Anatomic variations of the paranasal sinuses: CT examination for endoscopic sinus surgery. *Auris Nasus Larynx* 1999;26:39-48.
- Yeoh KH, Tan KK. The optic nerve in the posterior ethmoid in Asians. *Acta Otolaryngol* 1994;114:329-36.
- Thanaviratananich S, Chaisiwamongkol K, Kraitrakul S, Tangsawad W. The prevalence of an Onodi cell in adult Thai cadavers. *Ear Nose Throat J* 2003;82:200-4.