

## Letter to the Editor

## RE : The Early Detection of Recurrence of Malignant Peripheral Nerve Sheath Tumor by Frequent Magnetic Resonance Imaging

Chang Sub Lee, M.D.

Department of Neurosurgery, Jeju National University School of Medicine, Jeju, Korea

Dear Editor

In the year 2010, my colleagues and I published an article entitled "The early detection of recurrence of malignant peripheral nerve sheath tumor by frequent magnetic resonance imaging<sup>1)</sup>" in the January 2010 issue of this journal. The presented patient showed two times of tumor recurrence around the primary site and gross total removals were achieved in both instances. In this article, I advocated the usefulness of frequent magnetic resonance imaging (MRI) at the primary focus in case of a malignant peripheral nerve sheath tumor (MPNST). It was recommended because it seems a local recurrence is favored rather than the distant metastasis by MPNST. However, I want to share more information about this case thereafter.

After the third surgery, I had kept watching the patient's primary focus by using a MRI per every three to six months. Twenty-six months after the third surgery, another recurrence with any relevant symptoms was detected on MRI. The tumor was 5 mm in diameter and located within the intradural extramedullary space at the 6th thoracic spinal level. On the other hand, the original tumor and the previous two recurrences also were all detected at the 8th to 9th thoracic spine level. Actually the recurred tumor mass was well demarcated from surrounding tissue and a gross total removal was also achieved once more like it was at the previous three times of surgery. The tumor was proven as MPNST by pathologic examination. Neither radiation therapy, nor chemotherapy was given.

Since the fourth surgery four years passed and no more recurrence was detected. The patient remained in a paraplegia since the initial occurrence of tumor. But besides of that the patient's general condition is still excellent. The observation will

be conducted by MRI every six months.

### Reference

1. Lee CS, Huh JS, Chang JW, Park JK : The early detection of recurrence of malignant peripheral nerve sheath tumor by frequent magnetic resonance imaging. *J Korean Neurosurg Soc* 47 : 51-54, 2010



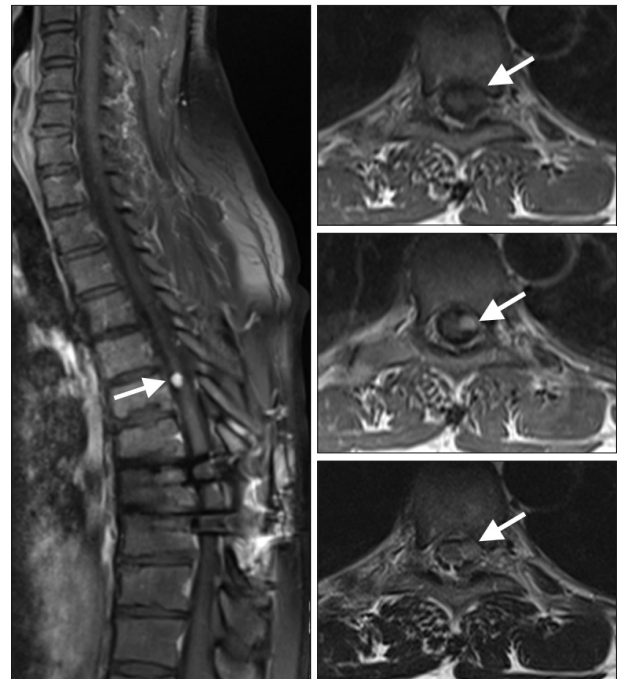

**Fig. 1.** Magnetic resonance images show a well enhanced intradural and extramedullary located mass (white arrow) on 6th thoracic spine level.

• Received : January 6, 2014 • Revised : February 28, 2014 • Accepted : June 11, 2014

• Address for reprints : Chang Sub Lee, M.D.

Department of Neurosurgery, Jeju National University Hospital, 15 Aran 13-gil, Jeju 690-767, Korea

Tel : +82-64-717-1624, Fax : +82-64-717-1131, E-mail : nschangsub@jejunu.ac.kr

• This is an Open Access article distributed under the terms of the Creative Commons Attribution Non-Commercial License (<http://creativecommons.org/licenses/by-nc/3.0>) which permits unrestricted non-commercial use, distribution, and reproduction in any medium, provided the original work is properly cited.