

The genial tubercle: A prospective novel landmark for the diagnosis of mandibular asymmetry

Seung-Youp Lee^a
Dong-Soon Choi^{b,c}
Insan Jang^{b,c}
Geun-Su Song^b
Bong-Kuen Cha^{b,c}

^aDepartment of Orthodontics, School of Dentistry, Chonbuk National University, Jeonju, Korea

^bDepartment of Orthodontics, College of Dentistry, Gangneung-Wonju National University, Gangneung, Korea

^cResearch Institute of Oral Sciences, College of Dentistry, Gangneung-Wonju National University, Gangneung, Korea

Introduction: Identifying menton (Me) on posteroanterior cephalograms and three-dimensional (3D) cone-beam computed tomography (CBCT) images is difficult, because the midpoint of the symphyseal area is not identifiable after the mandibular symphysis fuses at an early age. The aim of this study was to evaluate the reliability of the identification of the genial tubercle (GT) in patients with mandibular asymmetry and to compare it with that of the traditional landmark, Me. **Methods:** The samples comprised 20 CBCT images of adults with mandibular asymmetry. Two examiners performed the identifications and measurements. Me and GT were marked, and the anteroposterior, vertical, and transverse distances to the three reference planes were measured on 3D-reconstructed CBCT images. The intra- and inter-examiner reliability of landmark identification of Me and GT were assessed using the intraclass correlation coefficient (ICC) and Bland-Altman plots. **Results:** The Me and GT landmarks showed excellent reliability ($ICC \geq 0.993$) three-dimensionally. In the transverse evaluation, the ICC values of the GT (range, 0.997–0.999) tended to be slightly higher than those of Me (range, 0.993–0.996). In the Bland-Altman plots for the two separate assessments, Me showed a maximum error of 1.76 mm in the transverse direction, whereas the GT showed a maximum error of 0.96 mm in the 95% limit. **Conclusions:** Our results suggest that both Me and GT are clinically reliable and equally useful landmarks for the evaluation of mandibular asymmetry on CBCT images.

[Korean J Orthod 2017;47(1):50–58]

Key words: Cone-beam computed tomography, Three-dimensional cephalometrics, Genial tubercle, Menton

Received March 16, 2016; Revised June 9, 2016; Accepted July 2, 2016.

Corresponding author: Bong-Kuen Cha.

Professor, Department of Orthodontics, Gangneung-Wonju National University Dental Hospital, Jukheon-gil 7, Gangneung 25457, Korea.

Tel +82-33-640-3192 e-mail korth@gwnu.ac.kr

The authors report no commercial, proprietary, or financial interest in the products or companies described in this article.

© 2017 The Korean Association of Orthodontists.

This is an Open Access article distributed under the terms of the Creative Commons Attribution Non-Commercial License (<http://creativecommons.org/licenses/by-nc/4.0>) which permits unrestricted non-commercial use, distribution, and reproduction in any medium, provided the original work is properly cited.

INTRODUCTION

One of the most important factors for reliable cephalometric analysis is the easy identification of cephalometric reference points. For more than half a century, menton (Me) and pogonion (Pog) have been used as reference points for the vertical and sagittal evaluation of the mandible in traditional cephalometric analysis.^{1,2} Me has also been widely used as a midpoint of the mandible to evaluate the transverse midline deviation of the mandible and/or the mandibular incisors on posteroanterior (PA) cephalograms.³⁻⁵

Cone-beam computed tomography (CBCT) has recently been introduced to the field of orthodontics, and it has been widely used for orthodontic diagnosis and treatment planning.^{6,7} Compared to conventional cephalography, CBCT allows three-dimensional (3D) craniofacial analysis with higher accuracy and less distortion.^{8,9} However, whether CBCT is more reliable than conventional cephalography is open to discussion,¹⁰⁻¹² because most landmarks developed for conventional lateral cephalography are still used for CBCT with only minor modifications.

Many CBCT studies on craniofacial asymmetry have used Me as the landmark for the most inferior midpoint of the mandible.¹³⁻¹⁵ In their CBCT study, Sievers et al.¹⁴ specifically defined Me as the lower border of the mid-mandibular suture. A previous archaeological study showed that the mandibular symphysis closes at 7–8 months of age.¹⁶ From this point, the identification of the mid-mandibular suture, i.e., the mandibular symphysis, is considered difficult. Other authors^{13,17} have defined Me as the most inferior midpoint of the chin on the outline of the mandibular symphysis. In other words, Me is not a biological structure existing anatomically on the midline of the mandible, but rather an artificial landmark that is defined geometrically. Therefore, in principle, Me is only valid if the most inferior point of the chin is identical to the midpoint of the chin on the symphyseal outline. However, it is questionable whether Me is a valid landmark even in patients with mandibular asymmetry, in whom the most inferior point may not be identical to the midline. Considering this discrepancy, it is worth studying alternative anatomical structures around the symphyseal area that can be used as landmarks for the midpoint of the mandible.

The genial tubercle (GT), also known as the mental spine, is a slight projection found on the lingual side of the mandibular symphysis. The GT may have four tubercles (the superior, inferior, right, and left tubercles), and it provides attachment for the genioglossus and geniohyoid muscles. The GT has only been described in a few orthodontic literatures,^{18,19} and it has been used as the mandibular reference midpoint to evaluate the

midline deviation of the mandibular incisors on occlusal or periapical radiographs. To date, however, few studies have used the GT as a landmark to evaluate mandibular asymmetry, because its identification on conventional PA cephalograms is made difficult by image distortion and the superimposition of adjacent structures. Recently, the GT was used as the midpoint of the mandible in a few CBCT studies on mandibular asymmetry.^{20,21}

Easy identification is an essential criterion for a reliable landmark. However, there is no consensus on and evidence of GT being a reliable landmark on 3D CBCT images, especially in patients with mandibular asymmetry. The aim of this study was to evaluate the reliability of the identification of the GT on CBCT images and to compare it with that of the traditional landmark, the Me.

MATERIALS AND METHODS

Samples

This study was reviewed and approved by the ethics committee of Gangneung-Wonju National University Dental Hospital (IRB 2013-10). Twenty CBCT images (9 female and 11 male patients; aged [mean \pm standard deviation, SD], 23.9 \pm 6.9 years) were arbitrarily collected from the patient archive of the Department of Orthodontics, Gangneung-Wonju National University Dental Hospital. The inclusion criteria were as follows: (1) age more than 17 years, (2) mandibular asymmetry confirmed using frontal facial photographs, and (3) dental midline deviation greater than 2 mm in the dental cast.

3D measurement of Me and GT on CBCT images

The CBCT images were acquired using Alphard 3030 (Asahi Roentgen Ind. Co., Kyoto, Japan) with the following settings: tube current, 6.0 mA; tube voltage, 80 kV; scan time, 17 s; voxel size, 0.39 mm; and a single 360-degree rotation. All CBCT images used in the present study had the same field of view (200 \times 179 mm). 3D reconstructions of the CBCT scan data were performed using a 3D imaging software (OnDemand3D; Cybermed Co., Seoul, Korea). All landmark identifications and measurements were done on a 22-inch HP monitor (LE2201w; Hewlett-Packard, Houston, TX, USA) with a resolution of 1,680 \times 1,050 at 60 Hz.

Three reference planes were constructed for the 3D measurements. The Frankfort horizontal (FH) plane was defined as the plane passing through the bilateral orbitales and the right porion. The midsagittal plane was defined as the plane perpendicular to the FH plane and passing through nasion and opisthion. The coronal plane was defined as the plane passing through nasion and perpendicular to the FH plane and the midsagittal plane.

Me and GT were identified using the 3D-reconstructed image as well as the horizontal, sagittal, and coronal views, followed by the measurement of the distances from these landmarks to the three reference planes (Figure 1). Me was defined as the most inferior midpoint on the symphyseal outline, and GT was defined as the center of the four GTs of the mandible.

To determine the inter-examiner reliability of landmark identification of Me and GT, two examiners performed the identifications and measurements. Examiner SY is an orthodontist with more than 5 years of experience, and examiner GS is a second-year orthodontic resident. All three reference planes were oriented in all CBCT images before examination. To ensure blind testing, the image files were saved on the computer with only the sample numbers. One examiner opened the images and marked the landmarks and saved the images under a new file name. The reference planes were blinded during landmark identification. Then, the second examiner

conducted the same examination and saved the images under another new file name.

To determine the intra-examiner reliability, both the examiners repeated the examinations 1 week later. The re-examined images were saved in different folders. The anteroposterior, vertical, and transverse distances from the landmarks (Me and GT) to the reference planes were measured after all marking was completed by the two examiners.

Statistical analysis

All measurements showed a normal distribution on the Shapiro-Wilk test ($p > 0.05$). The intra- and inter-examiner reliability of landmark identification of Me and GT was assessed using the intraclass correlation coefficient (ICC). Additionally, Bland-Altman plots were used to compare the reliability of identification of the GT with that of Me along the transverse axis. All statistical analyses were performed using PASW version

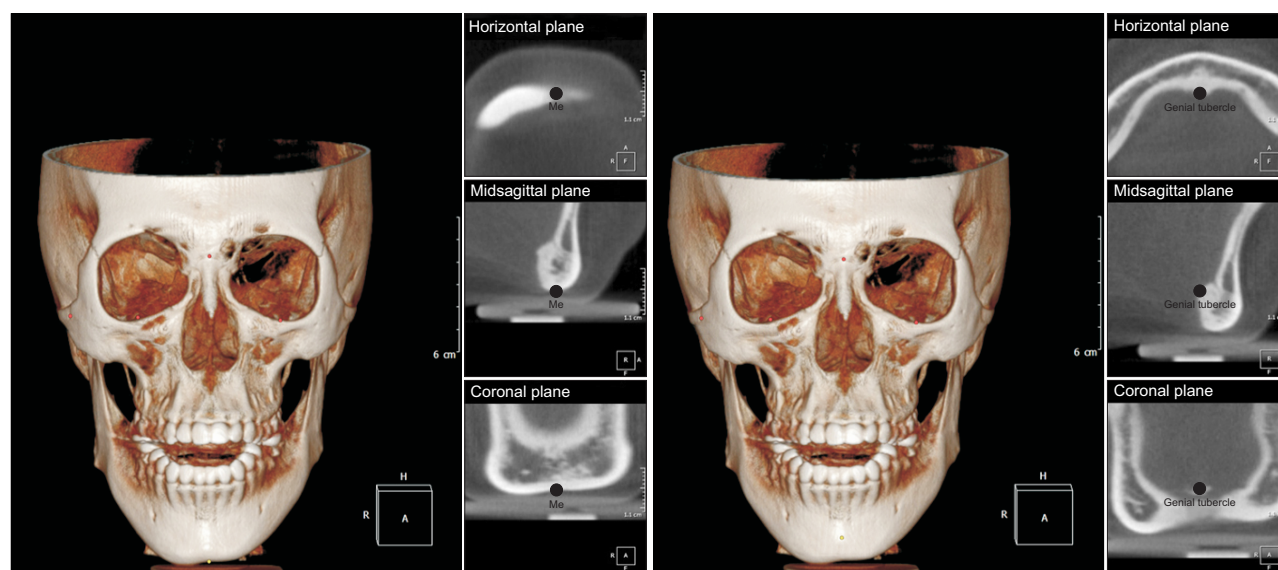

Figure 1. Identification of the menton (Me) and genial tubercle points on cone-beam computed tomography images.

Table 1. Intra-examiner reliability (first examination vs. second examination)

Landmark	Axis	Examiner A (SY)		Examiner B (GS)	
		r	p-value	r	p-value
Menton	Anteroposterior	1.000	< 0.001	0.999	< 0.001
	Vertical	1.000	< 0.001	1.000	< 0.001
	Transverse	0.993	< 0.001	0.996	< 0.001
Genial tubercle	Anteroposterior	1.000	< 0.001	1.000	< 0.001
	Vertical	0.998	< 0.001	1.000	< 0.001
	Transverse	0.998	< 0.001	0.999	< 0.001

Table 2. Inter-examiner reliability (examiner A vs. examiner B)

Landmark	Axis	First examination		Second examination	
		r	p-value	r	p-value
Menton	Anteroposterior	0.999	< 0.001	0.999	< 0.001
	Vertical	1.000	< 0.001	1.000	< 0.001
	Transverse	0.995	< 0.001	0.993	< 0.001
Genial tubercle	Anteroposterior	1.000	< 0.001	1.000	< 0.001
	Vertical	0.999	< 0.001	0.998	< 0.001
	Transverse	0.997	< 0.001	0.999	< 0.001

18.0 (IBM Co., Armonk, NY, USA).

RESULTS

Table 1 and Table 2 show the intra- and inter-examiner reliability of identification of Me and GT, respectively. Both the landmarks showed generally excellent reliability ($ICC \geq 0.993$). Three-dimensionally, both points showed greater ICC values in the anteroposterior and vertical directions than in the transverse direction. In the transverse direction, the ICC values of GT (range, 0.997–0.999) tended to be slightly higher than those of Me (range, 0.993–0.996).

The reliability of landmark identification along the transverse axis was evaluated in greater detail by using Bland-Altman plots. Table 3 and Figure 2 show the Bland-Altman plots of the difference against means for the two separate assessments. According to the Bland-Altman plots, both landmarks showed very small mean differences for the two separate assessments (ranging from 0.01 to 0.13 mm for Me, and from 0.01 to 0.11 mm for the GT). However, Me showed a greater SD (range, 0.61–0.82 mm) than did the GT (range, 0.26–0.45 mm), i.e., compared to the GT, Me showed slightly less intra- and inter-examiner reliability. Me showed a maximum error of 1.76 mm at the 95% limit, whereas the GT showed a maximum error of 0.96 mm at the 95% limit.

DISCUSSION

CBCT is known to overcome the possible inherent errors of conventional two-dimensional (2D) radiography, such as magnification error, image distortion, and the superimposition of structures.²² Gribel et al.⁸ reported no significant differences (mean difference, 0.1 mm) between CBCT measurements and direct craniometric measurements. Despite the high accuracy of 3D CBCT images, identifying landmarks located on flat or broad surfaces is sometimes difficult. For example, van Vlijmen et al.¹¹ compared the intra-observer reliability for 2D PA

Table 3. Intra- and inter-examiner differences (mm) in the transverse position of the menton and genial tubercle

Bland-Altman plots	Menton	Genial tubercle
Intra-examiner differences by examiner A		
Mean	−0.16	−0.08
SD	0.82	0.45
Mean + 1.96 SD (95%)	1.45	0.81
Mean − 1.96 SD (5%)	−1.76	−0.96
Intra-examiner differences by examiner B		
Mean	−0.01	−0.11
SD	0.61	0.26
Mean + 1.96 SD (95%)	1.19	0.39
Mean − 1.96 SD (5%)	−1.20	−0.62
Inter-examiner differences on the first examination		
Mean	−0.02	0.03
SD	0.70	0.49
Mean + 1.96 SD (95%)	1.36	0.98
Mean − 1.96 SD (5%)	−1.40	−0.93
Inter-examiner differences on the second examination		
Mean	0.13	−0.01
SD	0.80	0.37
Mean + 1.96 SD (95%)	1.70	0.71
Mean − 1.96 SD (5%)	−1.44	−0.73

SD, Standard deviation.

cephalograms and 3D-reconstructed CBCT images and found that the angular measurements, including the location of the Me, had significantly lower reliability values on CBCT images than on conventional 2D radiographs.

However, many researchers and clinicians have used Me for the evaluation of mandibular asymmetry on CBCT images,^{13–15,17,23} even though some studies, including the above-mentioned study, reported lower reliability of identification of the Me on 3D CT or

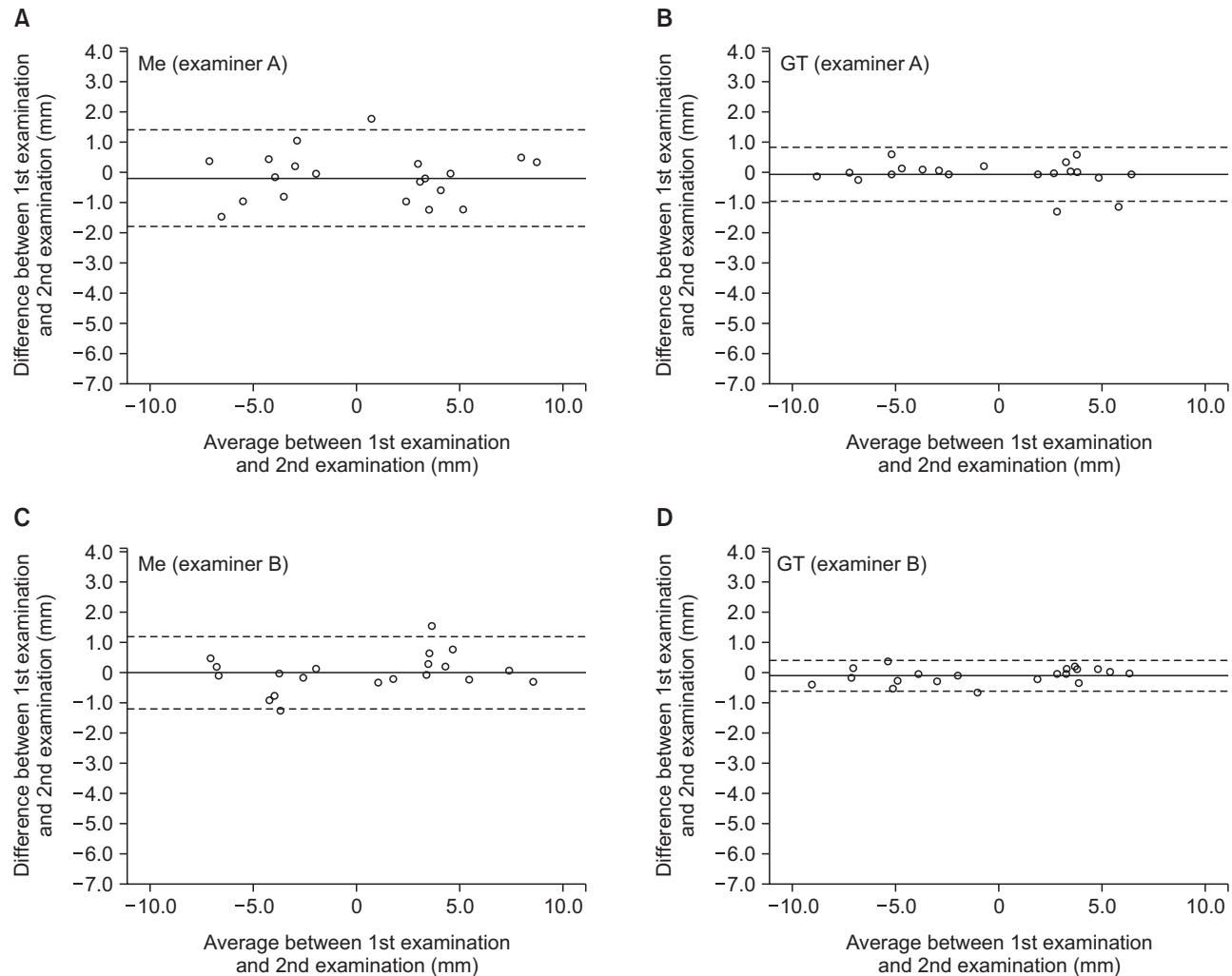

Figure 2. Bland-Altman plots showing the agreement of the transverse position of the menton (Me) and genial tubercle (GT) points between the first and second examinations. **A** and **B**, assessed by examiner A; **C** and **D**, assessed by examiner B. The thick solid lines indicate the mean, and the dotted lines indicate the 95% limits (± 1.96 standard deviation) of agreement.

CBCT images than on 2D radiographs.^{10,11} This may be because most orthodontists are accustomed to conventional landmarks, such as Me, which have been used for more than half a century in 2D cephalometric analysis. However, the 3D definition of the conventional landmarks and their reliability should be confirmed for use in 3D CBCT images. In the present study, Me showed excellent reliability in terms of the ICC values. However, even though the intra-examiner differences (1.76 mm for examiner A and 1.20 mm for examiner B; $\pm 95\%$ limit) may be clinically insignificant, the small difference may result in erroneous diagnosis and treatment planning. According to the study by Kragsskov et al.¹⁰ who evaluated the intra- and inter-individual reliability of identification of Me on 3D CT images, the average intra-individual variation in the location of Me

was more than 2.0 mm on 3D CT images, which was greater than that on conventional PA cephalograms (1.0 mm).

Williams and Richtsmeier²⁴ categorized landmarks as “fuzzy,” “constructed,” or “biological” depending on their characteristics, and concluded that biological landmarks (i.e., foramina, bony processes, and muscle insertions) were less subjective than the other landmarks and, therefore, more appropriate for 3D CT. However, they categorized the Pog and Me as fuzzy landmarks, i.e., the definition of the landmark was larger than a single point. Therefore, the larger intra- and inter-examiner differences in the identification of Me in our study could have been caused by the peculiar characteristics of this landmark. Swennen et al.¹⁷ introduced step-by-step guidelines for more accurate landmark identification in

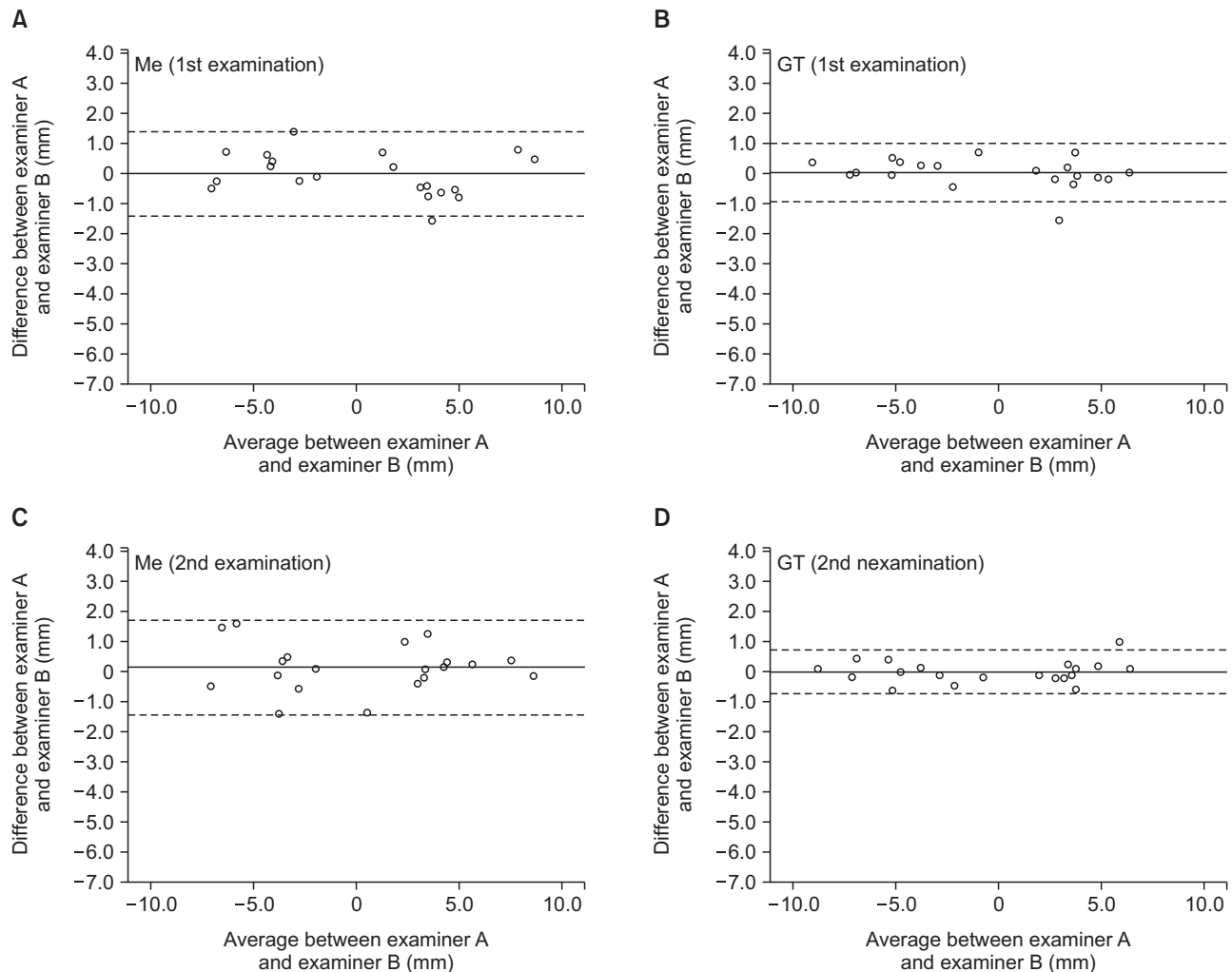

Figure 3. Bland-Altman plots showing the agreement of the transverse position of the menton (Me) and genial tubercle (GT) points between examiners A and B. **A** and **B**, first examination; **C** and **D**, second examination. The thick solid lines indicate the mean, and the dotted lines indicate the 95% limits (± 1.96 standard deviation) of agreement.

3D CBCT. According to their guidelines, in the first step, Me is defined as the most inferior point of the chin on the virtual lateral cephalogram; then, the position of Me is verified on the right and left profile views; and finally, it is verified on the base view of the 3D hard-tissue surface representation. Fuyamada et al.²⁵ also suggested that strict definitions on each of the three sectional images—initially on the sagittal plane, secondarily on the axial plane, and finally on the coronal plane—are required for ensuring sufficient reliability in landmark identification. In the present study, we also used all three sectional images (in the midsagittal, horizontal, and coronal planes) and the 3D surface-rendered images for accurate landmark localization. However, the verification of Me in the horizontal and coronal planes was not easy in some patients with mandibular asymmetry, in whom the most inferior point of the chin was not located in

the midsagittal plane.

All human have a fibrocartilaginous symphysis between the two mandibles in which lateral growth occurs during early development.²⁶ Therefore, mandibular symphysis can be considered embryologically as midline of the mandible. However, it is mostly impossible to determine the symphysis because it fuses at an early age.¹⁶ Therefore, we paid attention to the genial tubercle (mental spine) which locates on the mandibular symphysis. The genial tubercle provides attachment for the genioglossus and the geniohyoid muscles. In this sense, the GT can be categorized as a “biological” landmark. According to the study by Wang et al.²⁷ on the dimensions of the genial tubercle on CBCT images, the vertical height of the genial tubercle from the superior margin to the inferior margin was approximately 7.3 mm and 6.5 mm in adult male patients with Class

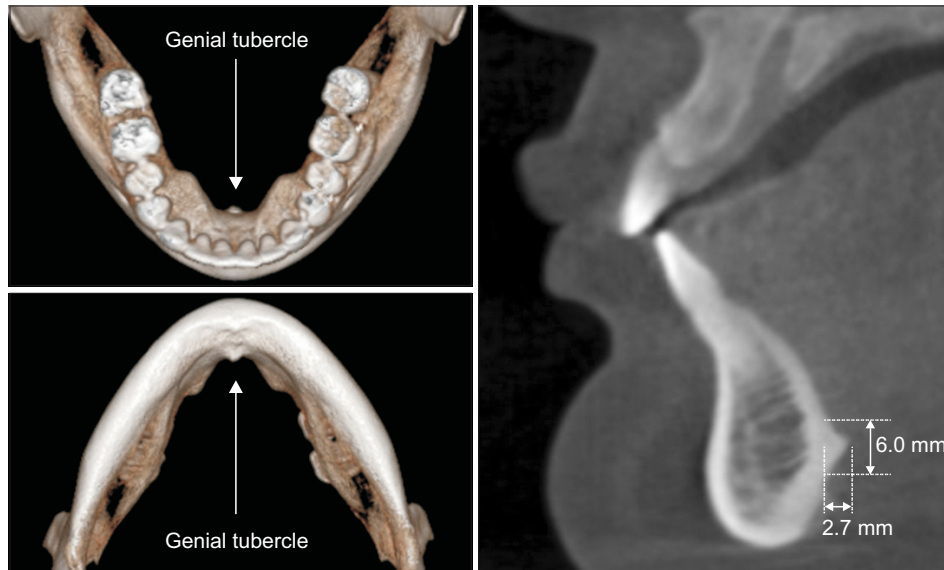

Figure 4. The genial tubercle observed in 39-year-old female who had Class I malocclusion and no facial asymmetry. The size of genial tubercle was 2.7 mm in height and 6.0 mm in vertical width, and located at 9.5 mm from the mandibular border and 30.0 mm from the lower incisor tip, and was coincident with the facial midline.

I and Class II skeletal types, respectively, and 7.9 mm and 6.7 mm in female patients with Class I and Class II skeletal types, respectively. The mean transverse width of the genial tubercle ranged from 7.1 mm to 8.2 mm in their sample groups. Moreover, this landmark lies on a sharp projection, making it easier to identify than other points located on broad curves. Therefore, identifying the GT on CBCT images is not difficult. Hueman et al.²⁸ also confirmed the accuracy of CBCT in determining the location of the GT in their study using 17 adult human cadavers. Figure 4 shows the genial tubercle observed in 39-year-old female who had Class I malocclusion and no facial asymmetry. The size of genial tubercle was 2.7 mm in height and 6.0 mm in vertical width, and located at 9.5 mm from the mandibular border and 30.0 mm from the lower incisor tip, and was coincident with the facial midline.

Our results also showed that the GT was as reliable a landmark as Me for the assessment of the midpoint of the mandible (Table 3). In a previous study, Major et al.²⁹ evaluated the reliability of Me and GT, together with 50 other landmarks, on PA cephalometric radiographs. Their study showed that the intra- and inter-examiner reliability, represented by the SD, was 0.66 mm and 0.96 mm, respectively, for Me and 0.64 mm and 0.84 mm, respectively, for the GT. The reliability of Me in the present study using 3D CBCT (SD range, 0.61–0.82 mm) was not great compared with the results of Major et al.²⁹ However, the reliability of the GT in the present study (SD range, 0.26–0.49 mm) was greater than that of the results reported by Major et al.,²⁹ suggesting that the identification of the GT on 3D CBCT images is not difficult, unlike that on 2D PA cephalometric radiographs.

With regard to the sample sizes for the ICC analysis, Bonett³⁰ reported that the optimal sample size for two ratings was 15 for ICC = 0.9, significance level (alpha) = 0.05, and width of confidence interval = 0.2. Therefore, our sample size of 20 was considered adequate for this study. The sharp point of the genial tubercles and absence of overlapping structures on CBCT images might enable better landmark identification. In some patients, however, two or four tubercles were identifiable on CBCT images. In such cases, we marked the midpoint between the two or four tubercles as the GT; however, this may be an inherent limitation of this landmark. Therefore, additional studies should be conducted to compare the GT with Me in patients with symmetric mandibles. The GT should also be studied from the points of view of muscle physiology and embryology.

CONCLUSION

Our results suggest that both Me and GT are clinically reliable and equally useful landmarks for the evaluation of mandibular asymmetry on CBCT images.

REFERENCES

1. Altamus LA. Horizontal and vertical dentofacial relationships in normal and class II division 1 malocclusion in girls 11–15 years*. *Angle Orthod* 1955;25:120–37.
2. Downs WB. Variations in facial relationships; their significance in treatment and prognosis. *Am J Orthod* 1948;34:812–40.
3. Ricketts RM. Cephalometric analysis and synthesis. *Angle Orthod* 1961;31:141–56.

4. Shah SM, Joshi MR. An assessment of asymmetry in the normal craniofacial complex. *Angle Orthod* 1978;48:141-8.
5. Vig PS, Hewitt AB. Asymmetry of the human facial skeleton. *Angle Orthod* 1975;45:125-9.
6. Bayome M, Park JH, Kook YA. New three-dimensional cephalometric analyses among adults with a skeletal Class I pattern and normal occlusion. *Korean J Orthod* 2013;43:62-73.
7. Rhee CH, Choi YK, Kim YI, Kim SS, Park SB, Son WS. Correlation between skeletal and dental changes after mandibular setback surgery-first orthodontic treatment: cone-beam computed tomography-generated half-cephalograms. *Korean J Orthod* 2015;45:59-65.
8. Gribel BF, Gribel MN, Frazão DC, McNamara JA Jr, Manzi FR. Accuracy and reliability of craniometric measurements on lateral cephalometry and 3D measurements on CBCT scans. *Angle Orthod* 2011;81:26-35.
9. Hassan B, van der Stelt P, Sanderink G. Accuracy of three-dimensional measurements obtained from cone beam computed tomography surface-rendered images for cephalometric analysis: influence of patient scanning position. *Eur J Orthod* 2009;31:129-34.
10. Kragsskov J, Bosch C, Gyldensted C, Sindet-Pedersen S. Comparison of the reliability of craniofacial anatomic landmarks based on cephalometric radiographs and three-dimensional CT scans. *Cleft Palate Craniofac J* 1997;34:111-6.
11. van Vlijmen OJ, Maal TJ, Bergé SJ, Bronkhorst EM, Katsaros C, Kuijpers-Jagtman AM. A comparison between two-dimensional and three-dimensional cephalometry on frontal radiographs and on cone beam computed tomography scans of human skulls. *Eur J Oral Sci* 2009;117:300-5.
12. Jung PK, Lee GC, Moon CH. Comparison of cone-beam computed tomography cephalometric measurements using a midsagittal projection and conventional two-dimensional cephalometric measurements. *Korean J Orthod* 2015;45:282-8.
13. de Moraes ME, Hollender LG, Chen CS, Moraes LC, Balducci I. Evaluating craniofacial asymmetry with digital cephalometric images and cone-beam computed tomography. *Am J Orthod Dentofacial Orthop* 2011;139:e523-31.
14. Sievers MM, Larson BE, Gaillard PR, Wey A. Asymmetry assessment using cone beam CT. A Class I and Class II patient comparison. *Angle Orthod* 2012;82:410-7.
15. Hwang HS, Hwang CH, Lee KH, Kang BC. Maxillo-facial 3-dimensional image analysis for the diagnosis of facial asymmetry. *Am J Orthod Dentofacial Orthop* 2006;130:779-85.
16. Becker MJ. Mandibular symphysis (medial suture) closure in modern Homo sapiens: preliminary evidence from archaeological populations. *Am J Phys Anthropol* 1986;69:499-501.
17. Swennen GRJ, Schutyser FAC, Hausamen JE. Three-dimensional cephalometry: a color atlas and manual. Berlin: Springer Science & Business Media; 2006.
18. Schwarz AM. *Lehrgang der Gebißregelung. Band I: Untersuchungsgang (Diagnostik)*. Wien: Urban & Schwarzenberg; 1951.
19. Schulze C. *Lehrbuch der Kieferorthopädie, Band 1*. Berlin: Quintessenz Verlags; 1980.
20. Minich CM, Araújo EA, Behrents RG, Buschang PH, Tanaka OM, Kim KB. Evaluation of skeletal and dental asymmetries in Angle Class II subdivision malocclusions with cone-beam computed tomography. *Am J Orthod Dentofacial Orthop* 2013; 144:57-66.
21. Kim SJ, Lee KJ, Lee SH, Baik HS. Morphologic relationship between the cranial base and the mandible in patients with facial asymmetry and mandibular prognathism. *Am J Orthod Dentofacial Orthop* 2013;144:330-40.
22. Nervina JM. Cone beam computed tomography use in orthodontics. *Aust Dent J* 2012;57 Suppl 1:95-102.
23. Lee BR, Kang DK, Son WS, Park SB, Kim SS, Kim YI, et al. The relationship between condyle position, morphology and chin deviation in skeletal Class III patients with facial asymmetry using cone-beam CT. *Korean J Orthod* 2011;41:87-97.
24. Williams FL, Richtsmeier JT. Comparison of mandibular landmarks from computed tomography and 3D digitizer data. *Clin Anat* 2003;16:494-500.
25. Fuyamada M, Nawa H, Shibata M, Yoshida K, Kise Y, Katsumata A, et al. Reproducibility of landmark identification in the jaw and teeth on 3-dimensional cone-beam computed tomography images. *Angle Orthod* 2011;81:843-9.
26. Lieberman DE, Crompton AW. Why fuse the mandibular symphysis? A comparative analysis. *Am J Phys Anthropol* 2000;112:517-40.
27. Wang YC, Liao YF, Li HY, Chen YR. Genial tubercle position and dimensions by cone-beam computerized tomography in a Taiwanese sample. *Oral Surg Oral Med Oral Pathol Oral Radiol* 2012; 113:e46-50.
28. Hueman EM, Noujeim ME, Langlais RP, Prihoda TJ, Miller FR. Accuracy of cone beam computed tomography in determining the location of the genial tubercle. *Otolaryngol Head Neck Surg* 2007;137:115-8.
29. Major PW, Johnson DE, Hesse KL, Glover KE.

Landmark identification error in posterior anterior cephalometrics. Angle Orthod 1994;64:447-54.
30. Bonett DG. Sample size requirements for estimating

intraclass correlations with desired precision. Stat Med 2002;21:1331-5.