

## CASE REPORT

# Congenital and Multiple Hobnail Hemangiomas

So Young Yoon, M.D.<sup>1</sup>, Hyuck Hoon Kwon, M.D.<sup>1</sup>, Hye Chan Jeon, M.D.<sup>1</sup>, Jong Hee Lee, M.D.<sup>2</sup>, Soyun Cho, M.D.<sup>1,2</sup>

Department of Dermatology, <sup>1</sup>Seoul National University College of Medicine, <sup>2</sup>Boramae Hospital, Seoul, Korea

Hobnail hemangioma (targetoid hemosiderotic hemangioma) is a vascular tumor affecting the limbs or trunk. Characteristically, the lesion has a "targetoid" clinical feature and dilated vascular spaces lined by hobnail endothelial cells at histologic examination. The age of onset is widely variable, from 5 ~ 67 years, typically occurring in young or middle-aged persons. It is usually apparent as a small solitary lesion. However, multiple lesions are identified sometimes. Herein, we report two cases of hobnail hemangioma in 7-year-old and 15-year-old males. Of note, the former case had a congenital lesion and the latter, multiple acquired lesions, which are both rare atypical presentations of the disease. (*Ann Dermatol* 23(4) 539 ~ 543, 2011)

**-Keywords-**

Congenital, Hemangioma, Multiple

## INTRODUCTION

Hobnail hemangioma (targetoid hemosiderotic hemangioma) is a benign vascular tumor that typically presents as a small, single lesion on the skin of the trunk or limb of a young or middle-aged adult<sup>1,2</sup>. The lesion has a characteristic 'targetoid' appearance, in which a violaceous papule is surrounded by an ecchymotic or brown ring that can expand or subsequently disappear, with persistence of

the central papule. In the Korean literature, there are 10 case reports. We report two additional cases of hobnail hemangioma revealed by typical clinical and histological appearance. Remarkably, one of them was a congenital lesion, never described before, and the other was a multiple hobnail hemangioma, which is also an atypical presentation.

## CASE REPORT

### Case 1

A 7-year-old boy presented with a dark brown papule with ecchymotic halo on the left upper back. According to the patient's mother, it had been there as a black macule since birth and recently the size had increased. The patient had no subjective symptoms and denied any history of trauma. On examination, the skin lesion was a 4 mm-sized, well-demarcated dark brown, irregularly shaped papule surrounded by a thin, pale area and a peripheral ecchymotic ring (Fig. 1). Histologic examination revealed dilated vascular channels with hobnail endothelial cells protruding into the lumen and occasional intra-

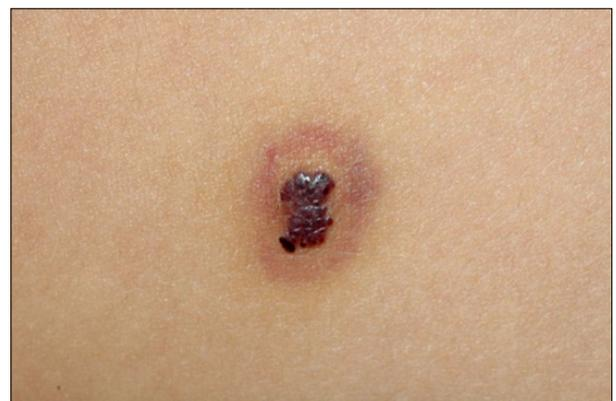

**Fig. 1.** A dark brown papule with ecchymotic halo on left upper back (case 1).

Received October 11, 2010, Revised November 27, 2010, Accepted for publication December 22, 2010

**Corresponding author:** Soyun Cho, M.D., Department of Dermatology, Boramae Hospital, 41 Boramae-gil, Dongjak-gu, Seoul 156-707, Korea. Tel: 82-2-870-2381, Fax: 82-2-870-3866, E-mail: sycho@snu.ac.kr

This is an Open Access article distributed under the terms of the Creative Commons Attribution Non-Commercial License (<http://creativecommons.org/licenses/by-nc/3.0>) which permits unrestricted non-commercial use, distribution, and reproduction in any medium, provided the original work is properly cited.



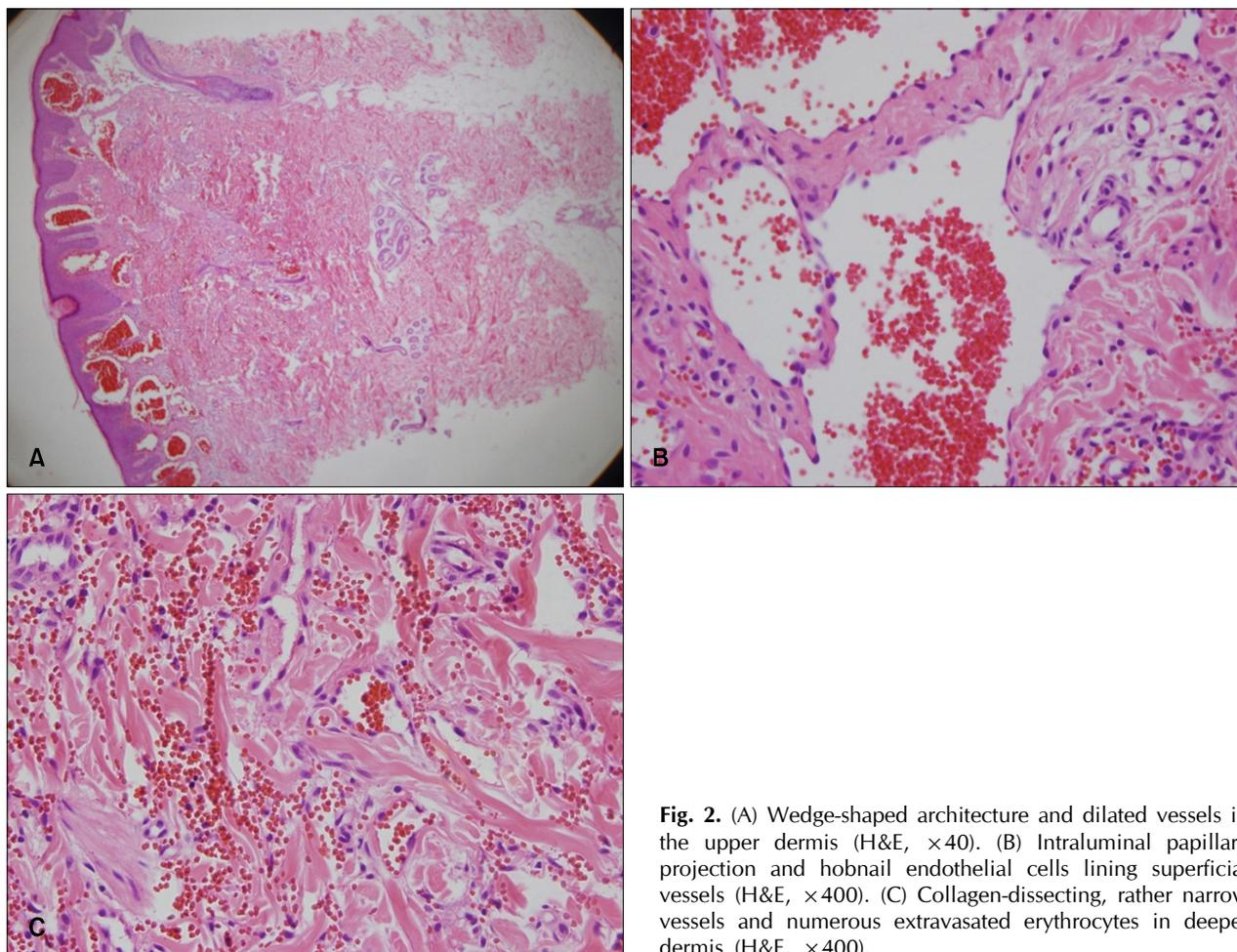

**Fig. 2.** (A) Wedge-shaped architecture and dilated vessels in the upper dermis (H&E,  $\times 40$ ). (B) Intraluminal papillary projection and hobnail endothelial cells lining superficial vessels (H&E,  $\times 400$ ). (C) Collagen-dissecting, rather narrow vessels and numerous extravasated erythrocytes in deeper dermis (H&E,  $\times 400$ ).



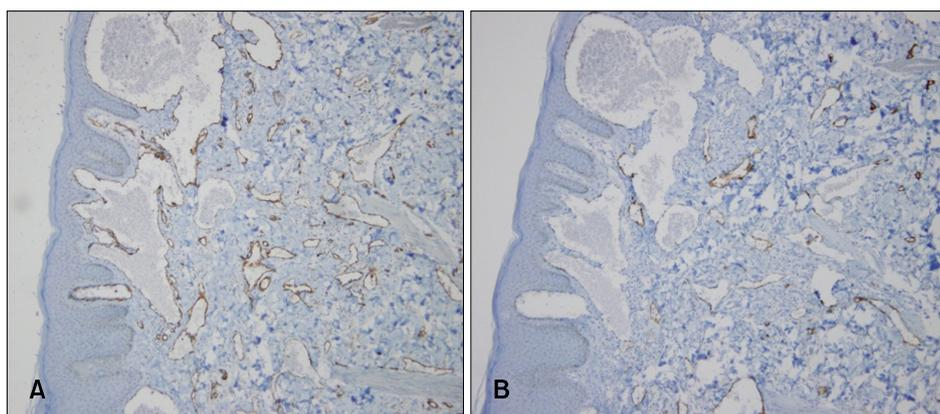

**Fig. 3.** Strongly positive reaction with CD31 (A) and focal positive reaction with D2-40 (B) ( $\times 100$ ).

luminal papillary projections in the upper dermis. Deeper in the dermis, the vascular channels were thinner and seemed to dissect the collagen bundles. There were numerous extravasated erythrocytes (Fig. 2). Immunohistochemistry with monoclonal antibodies revealed strongly positive reaction with CD31 and focal positive reaction with CD34 and D2-40 (Fig. 3). The lesion disappeared

completely following punch biopsy, and no recurrence was observed.

### Case 2

A 15-year-old boy presented with two dusky red to brown plaques on the medial and lateral aspect of the left knee that appeared 12 and 4 years ago, respectively. The pa-

tient had no subjective symptoms and denied any history of trauma. The patient said that these lesions had been indurated small papules but recently the size had increased and the color darkened progressively. Physical examination revealed two dusky erythematous plaques about 2 cm in size with surrounding ecchymotic macular rings (Fig. 4). A 4-mm skin biopsy was performed from the superolateral lesion to rule out verrucous hemangioma and Kaposi's sarcoma. Histologic examination was very similar to that of the first case, and additionally hemosiderin deposition was widely present in the dermis (Fig. 5). HHV-8 staining was negative. The lesions improved substantially following intermittent triamcinolone intral-lesional injections and pulsed dye laser treatment.



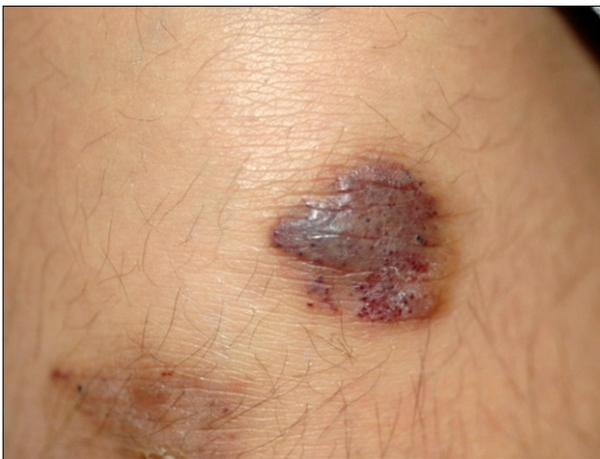

**Fig. 4.** Two dusky red to brown plaques with surrounding ecchymotic macular rings on the left knee (case 2).



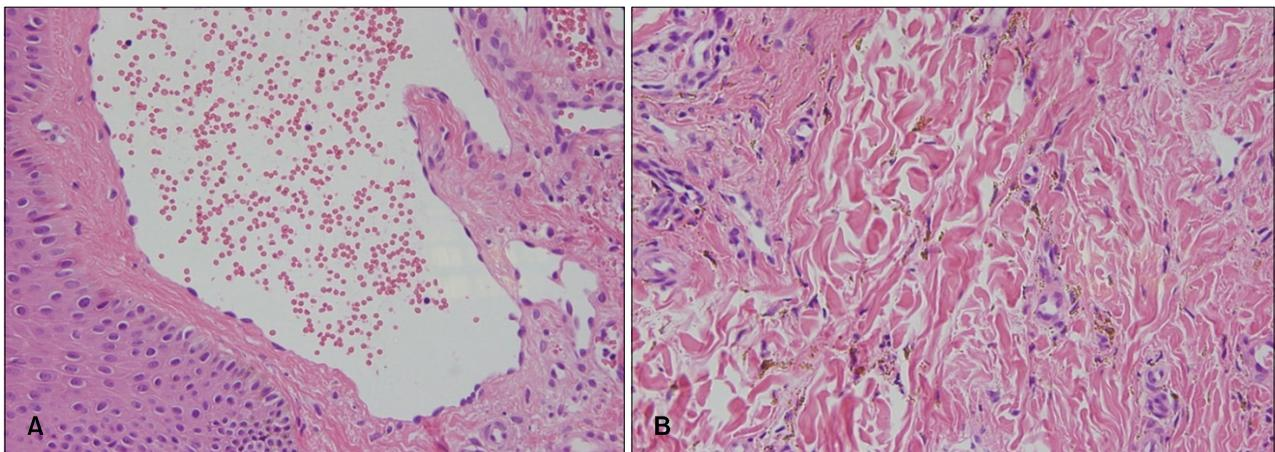

**Fig. 5.** (A) Intraluminal papillary projection and hobnail endothelial cells lining superficial dilated vessels (H&E,  $\times 400$ ). (B) Hemosiderin deposits in deeper dermis (H&E,  $\times 400$ ).

## DISCUSSION

Hobnail hemangioma was first reported by Santa Cruz and Aronberg in 1988<sup>3</sup>. A typical clinical appearance is a small solitary lesion consisting of a 2~3 mm-sized brown to violaceous papule surrounded by a thin, pale area and a peripheral ecchymotic ring. The characteristic targetoid appearance is due to peripheral hemorrhage and subsequent deposition of hemosiderin. However, these features are only present in a small percentage of cases and, most often, the clinical appearance is that of a red-blue or brown papule.

The etiology of hobnail haemangioma is unknown, but traumas to a pre-existing hemangioma and the influences of sex steroid hormones have been proposed<sup>4,6</sup>. Interestingly, some lesions in females change during the menstrual cycle or pregnancy.

Published reports of hobnail hemangioma reveal an equal gender incidence, with an age range of presentation of 5~67 years. It is identified more frequently in younger persons<sup>3</sup>. There are 10 case reports in the Korean literature<sup>7-16</sup> (Table 1). In those cases, skin lesions developed at 3~32-years-of-age. Nine patients had a solitary lesion, but one patient had two papules on the upper back and arm<sup>8</sup>. Five lesions arose in the lower extremities, four on the trunk and two on the upper extremities. Our 'case 1' is the youngest patient reported in Korea so far and is the first patient that has had the skin lesion since birth. 'Case 2' is the second case with two lesions after the first one reported in the Korean literature<sup>8</sup>.

Histologically, characteristic features are irregularly dilated vessels lined by hobnail endothelial cells in the superficial dermis and collagen-dissecting, rather narrow vessels in deeper dermis. The hobnail endothelial cell has

**Table 1.** Reported cases of hobnail hemangioma in the Korean literature

No.	Cases	Sex/Age	Duration	Location	Clinical finding	Immunohistochemistry & histochemistry	Outcome
1	Moon et al. <sup>7</sup>	M/23	5 years	Lower back	TP	Peals potassium ferrocyanide stain: hemosiderin deposits	Excision: disease free
2	Lee et al. <sup>8</sup>	M/28	5 years	Upper back & Rt. arm	TP	Peals potassium ferrocyanide stain: hemosiderin deposits	Punch biopsy: disease free
3	Seo et al. <sup>9</sup>	M/26	4 years	Lt. arm	Reddish papule	Factor VIII related antigen: positive CD34: positive	Excision: disease free
4	Oh et al. <sup>10</sup>	F/21	5 weeks	Lt. shin	Dusky red patch	Factor VIII related antigen: positive; <i>Ulex europaeus</i> agglutinin I: negative; CD34: strongly positive	Excision: recurrence
5	Park et al. <sup>11</sup>	F/33	1 year	Lt. abdomen	TP	Peals potassium ferrocyanide stain: hemosiderin deposits	Excision: disease free
6	Cho et al. <sup>12</sup>	F/29	1 year	Lt. shoulder	TP	Gomori iron stain: hemosiderin deposits; CD34: strongly positive	Excision: disease free
7	Yun et al. <sup>13</sup>	F/12	1 year	Rt. thigh	TP	Factor VIII related antigen: positive; CD31, CD34: positive	Excision: disease free
8	Roh et al. <sup>14</sup>	F/10	5 years	Lt. thigh	TP	Factor VIII related antigen: positive; CD34: positive	Excision: disease free
9	Yun et al. <sup>15</sup>	F/17	10 years	Rt. leg	TP	CD34: positive	Follow-up loss
10	Kang et al. <sup>16</sup>	F/8	5 years	Lt. heel	TP	CD34: positive; smooth muscle actin: positive	Follow-up loss
11	Present case 1	M/7	7 years	Upper back	TP	CD34: positive; CD31, D2-40: focal positive	Punch biopsy: disease free
12	Present case 2	M/15	12 years	Lt. knee	Dusky red plaques	Iron stain: hemosiderin deposits	TA III and pulsed dye laser: improved

M: male, F: female, Rt: right, Lt: left, TP: targetoid papule.

scanty cytoplasm and rounded nuclei that protrude into the lumen. Focally, intraluminal papillary projections can be seen in the superficial blood vessels. The vascular channels in the deeper dermis become much less conspicuous and eventually disappear completely. The whole architecture is wedge I-shaped, with a prominent superficial component. In the later stages, extensive stromal hemosiderin deposits are commonly seen.

The clinical differential diagnoses include melanocytic nevus, dermatofibroma, hemangioma and insect bite reaction. The microscopic differential diagnoses are the patch stage of Kaposi's sarcoma, retiform hemangioendothelioma, solitary angiokeratoma, progressive lymphangioma and eosinophilic hemangioma. It is especially important to distinguish hobnail hemangioma from the patch stage of Kaposi's sarcoma. Factors favoring Kaposi's sarcoma are the presence of plasma cells, spindle-shaped cells and apoptotic endothelial cells<sup>17</sup>.

The tumor origin is controversial. Santonja and Torrel<sup>18</sup> suggested a vascular origin for hobnail hemangioma since it had positive reaction with Factor VIII-related antigen, CD31 and CD34. However, Franke et al.<sup>19</sup> proposed that this tumor has a lymphatic origin because it revealed positive reaction with D2-40 and CD31, and a negative re-

action with CD34. In our first case, immunohistochemistry revealed a mild focal positive reaction with CD34 and D2-40 and strong positive reaction with CD31. These results imply that the origin is vascular endothelial cells, not lymphatic endothelial cells.

To our knowledge, all reported cases are acquired type. Here, we report two cases of hobnail hemangioma that are peculiar in that one is congenital and the other is multiple.

## REFERENCES

1. Mentzel T, Partanen TA, Kutzner H. Hobnail hemangioma ("targetoid hemosiderotic hemangioma"): clinicopathologic and immunohistochemical analysis of 62 cases. *J Cutan Pathol* 1999;26:279-286.
2. Guillou L, Calonje E, Speight P, Rosai J, Fletcher CD. Hobnail hemangioma: a pseudomalignant vascular lesion with a reappraisal of targetoid hemosiderotic hemangioma. *Am J Surg Pathol* 1999;23:97-105.
3. Santa Cruz DJ, Aronberg J. Targetoid hemosiderotic hemangioma. *J Am Acad Dermatol* 1988;19:550-558.
4. Morganroth GS, Tigelaar RE, Longley BJ, Luck LE, Leffell DJ. Targetoid hemangioma associated with pregnancy and the menstrual cycle. *J Am Acad Dermatol* 1995;32:282-284.
5. Ortiz-Rey JA, González-Ruiz A, San Miguel P, Alvarez C,

- Iglesias B, Antón I. Hobnail haemangioma associated with the menstrual cycle. *J Eur Acad Dermatol Venereol* 2005;19:367-369.
6. Christenson LJ, Stone MS. Trauma-induced simulator of targetoid hemosiderotic hemangioma. *Am J Dermatopathol* 2001;23:221-223.
  7. Moon TK, Chun YS, Chun SI, Chung KY. A case of targetoid hemosiderotic hemangioma. *Korean J Dermatol* 1999;37:627-630.
  8. Lee JR, Lee SW, Choi GS, Lee SC, Kim YK. A case of targetoid hemosiderotic hemangioma. *Ann Dermatol* 2001;13:228.
  9. Seo PG, Kang HA, Kim HO, Kim CW. A case of hobnail hemangioma. *Korean J Dermatol* 2001;39:1144-1147.
  10. Oh ST, Lee SD, Kim SU, Jang IG, Cho BK. A case of hobnail hemangioma. *Ann Dermatol* 2002;14:45.
  11. Park SY, Kim KH, Kim CW, Kim BC, Lee KS. A case of targetoid hemosiderotic hemangioma. *Korean J Dermatol* 2003;41:795-798.
  12. Cho KM, Kim TJ, Hwang KY, Lee JS, Lee SY, Park YL. A case of hobnail hemangioma. *Korean J Dermatol* 2003;41:1677-1680.
  13. Yun JH, Lee JY, Yoon TY. A case of targetoid hemosiderotic hemangioma. *Korean J Dermatol* 2007;45:197-199.
  14. Roh BH, Whang KU, Kim YM, Cho MK, Park YL, Lee JS. A case of childhood hobnail hemangioma. *Korean J Dermatol* 2007;45:979-982.
  15. Yun JH, Kim KR, Kim MK, Lee JY, Yoon TY. A case of targetoid hemosiderotic hemangioma. *Korean J Dermatol* 2008;46:554-556.
  16. Kang YS, Kim SW, Park SH, Lee UH, Park HS, Jang SJ. A case of hobnail hemangioma that occurred together with angioliopoma. *Korean J Dermatol* 2009;47:718-721.
  17. Chor PJ, Santa Cruz DJ. Kaposi's sarcoma. A clinicopathologic review and differential diagnosis. *J Cutan Pathol* 1992;19:6-20.
  18. Santonja C, Torrelo A. Hobnail hemangioma. *Dermatology* 1995;191:154-156.
  19. Franke FE, Steger K, Marks A, Kutzner H, Mentzel T. Hobnail hemangiomas (targetoid hemosiderotic hemangiomas) are true lymphangiomas. *J Cutan Pathol* 2004;31:362-367.